

KASIM 2026

BEYİN FIRTINASI

ANATOMİ | Q

Uzm. Dr. Tamer

0537 401 61 92

drtameranatomy

dusakademisianatomy

dusakademisi.com

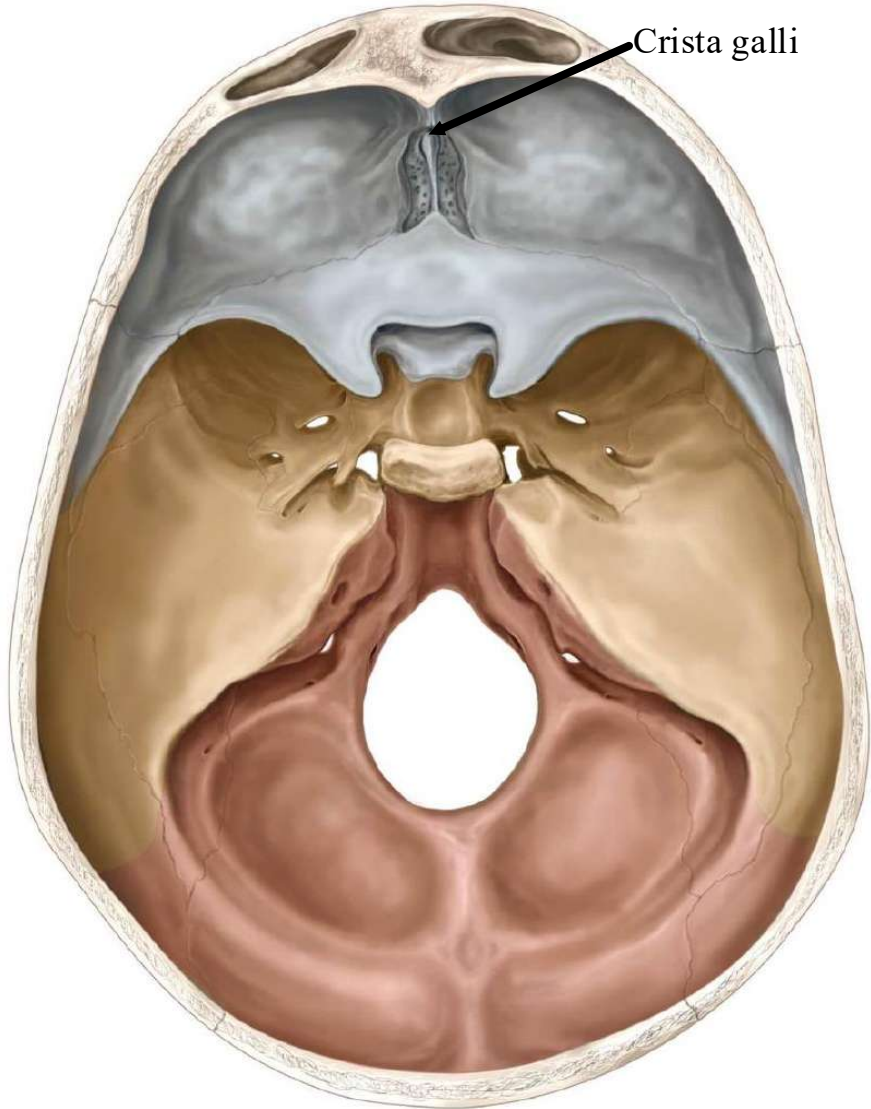

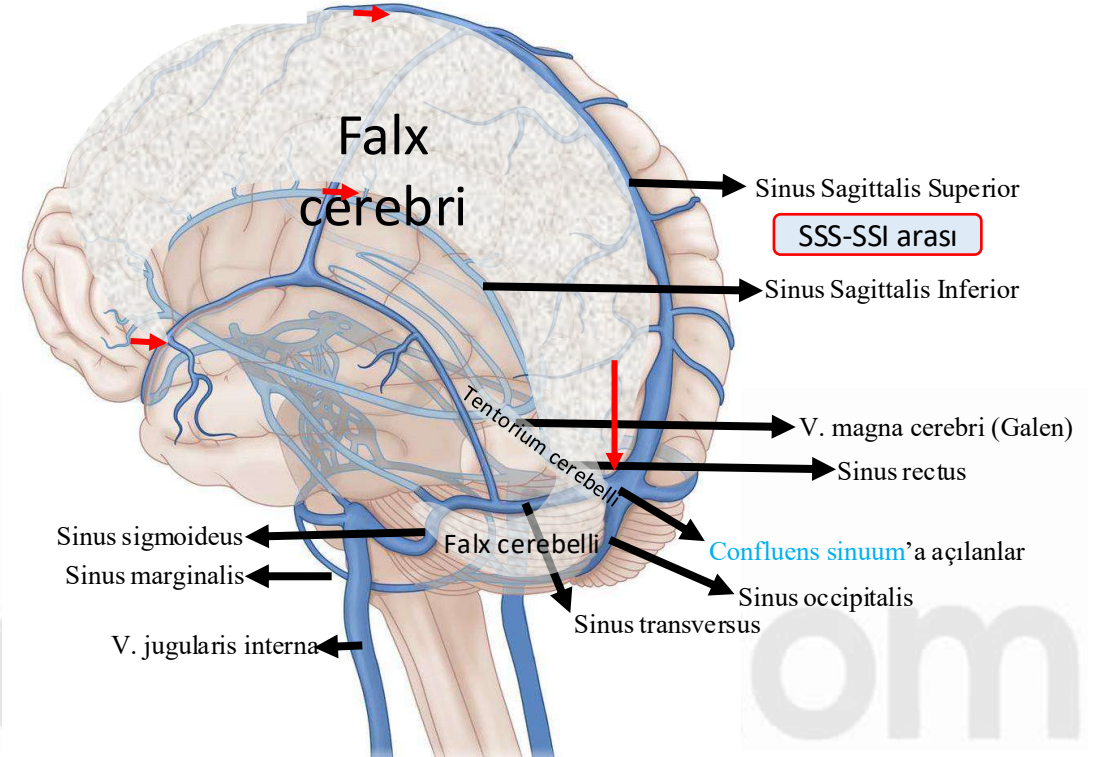

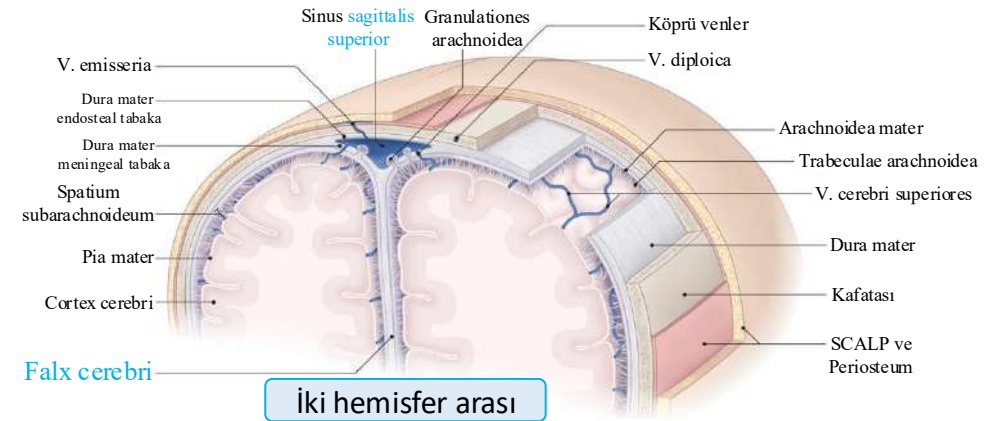

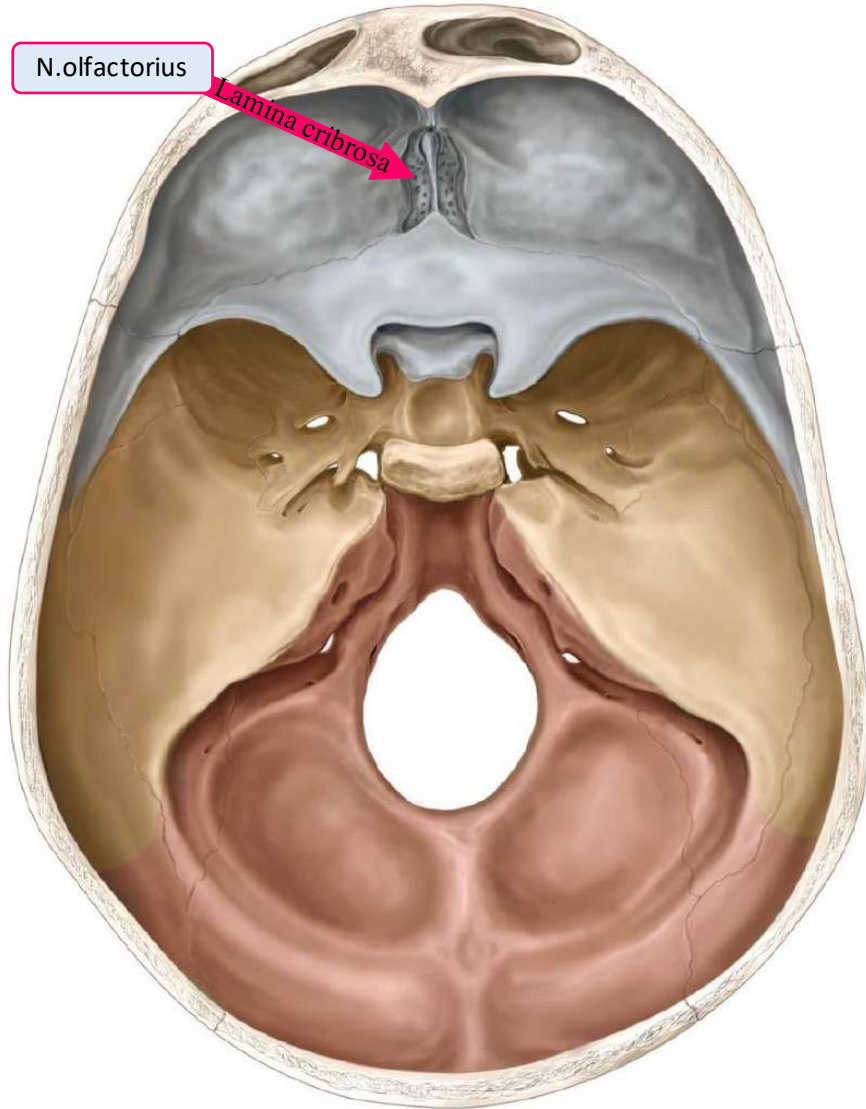

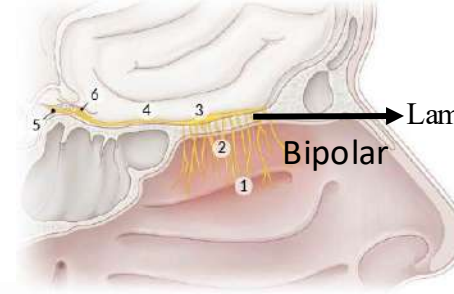

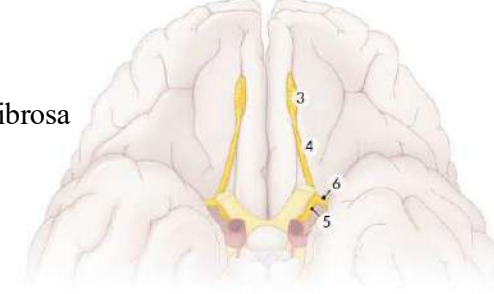

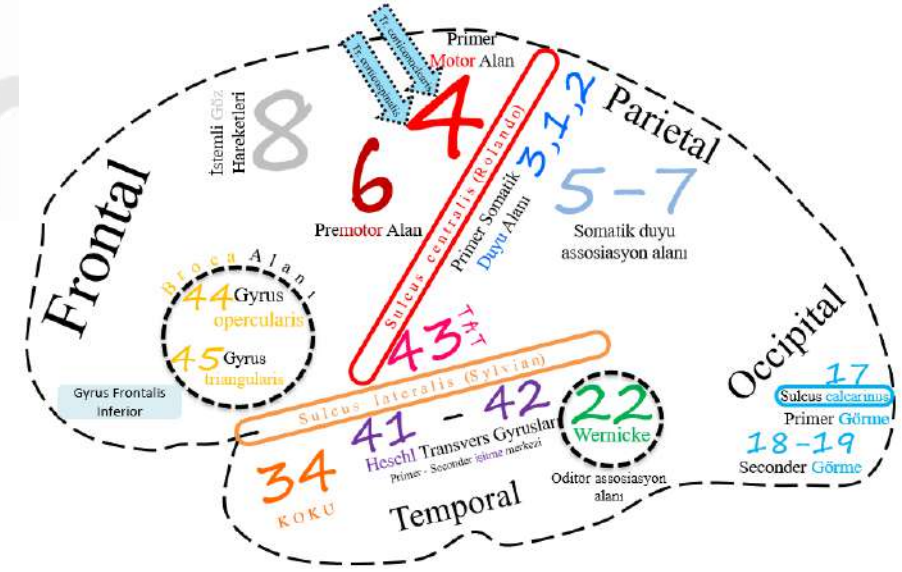

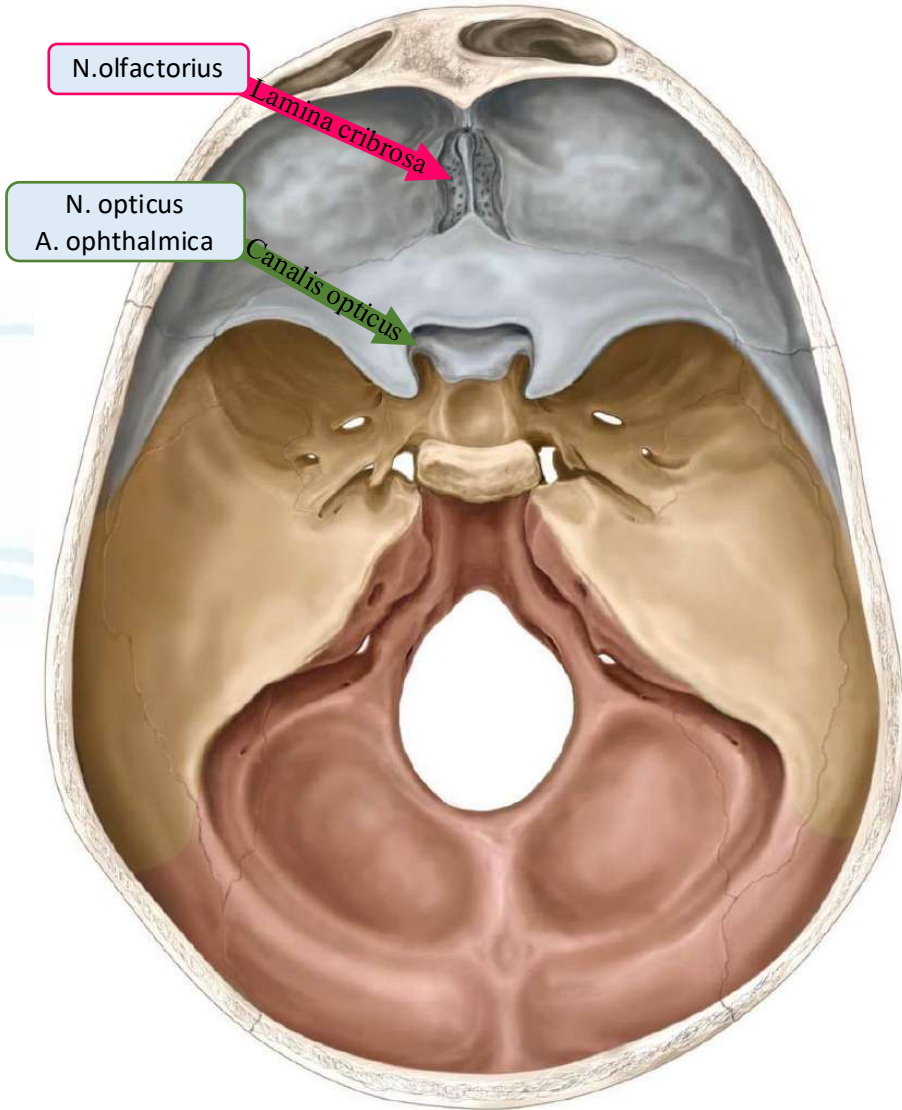

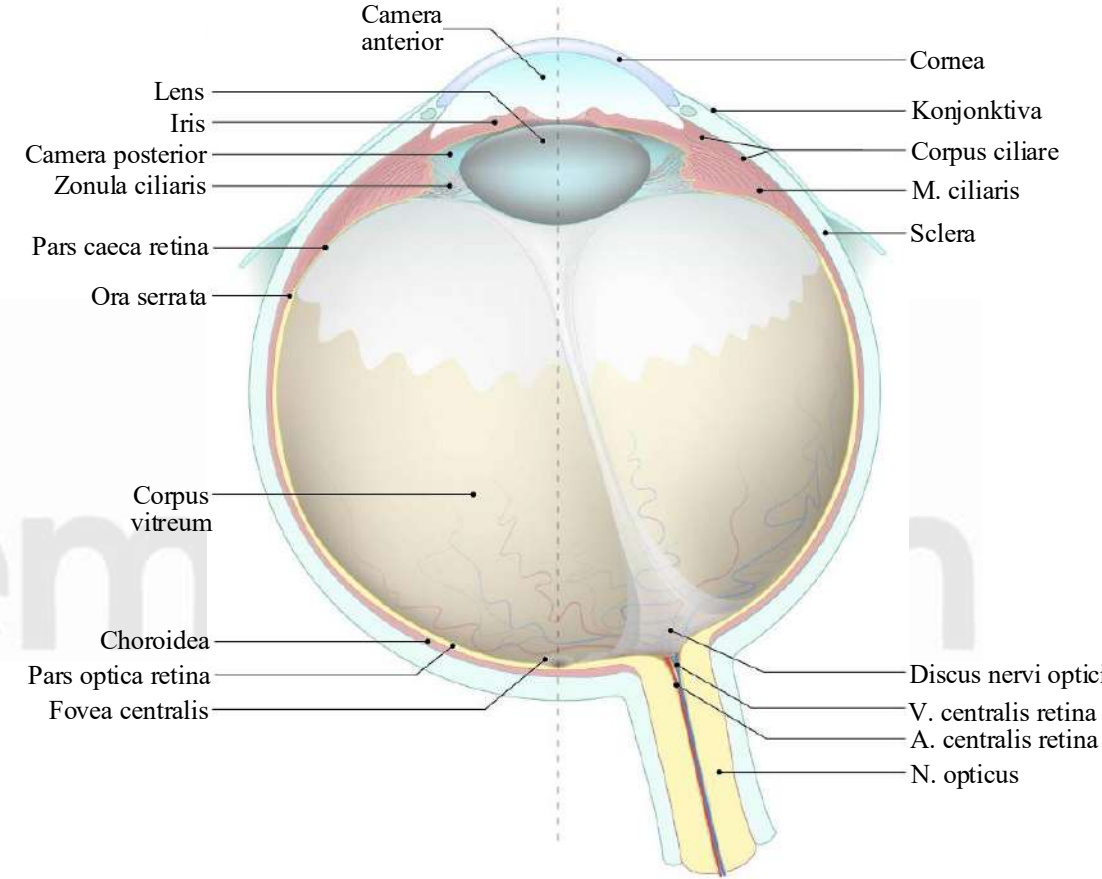

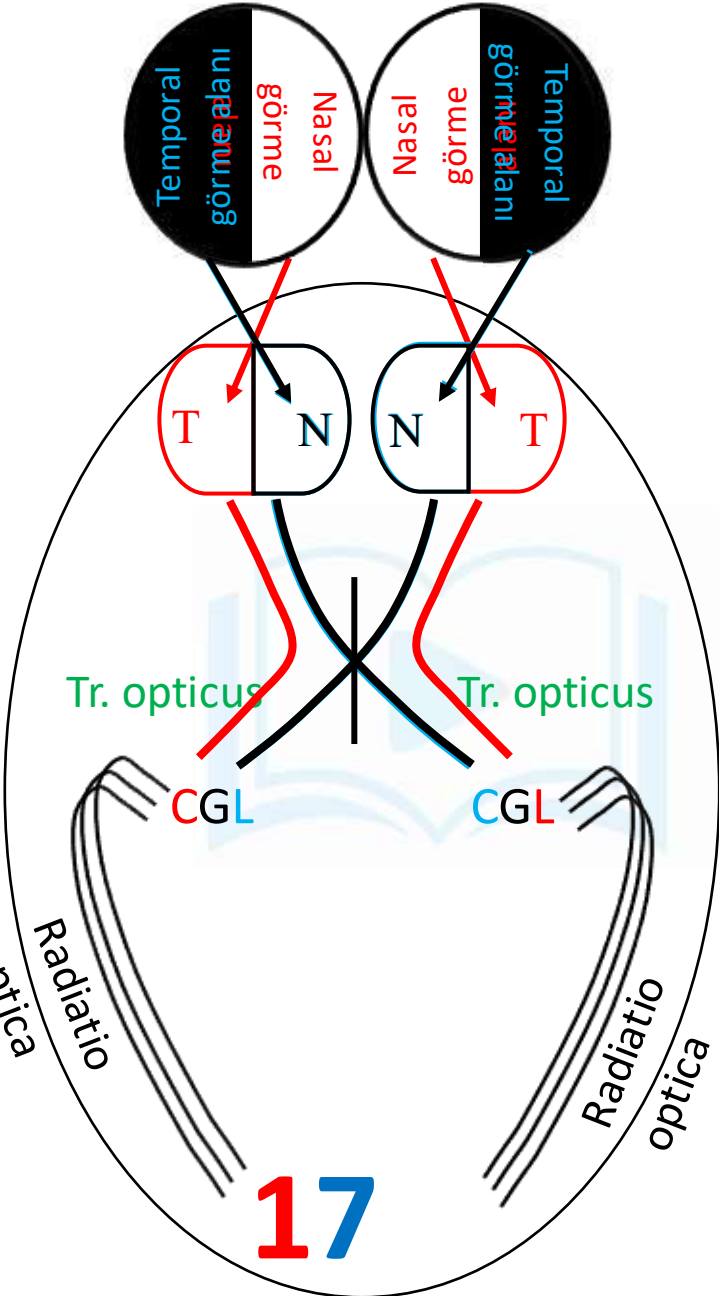

Bitemporal heteronymous hemianopia
17



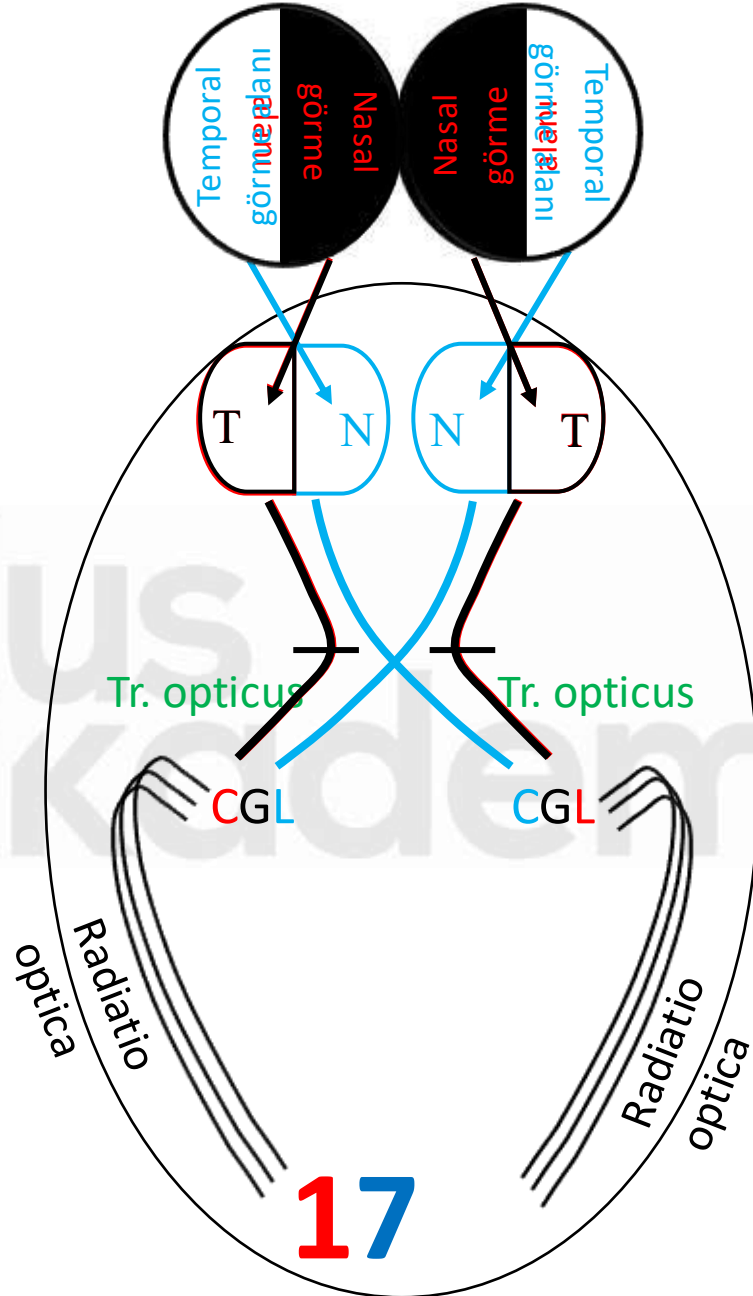

Binasal heteronymous hemianopia
17

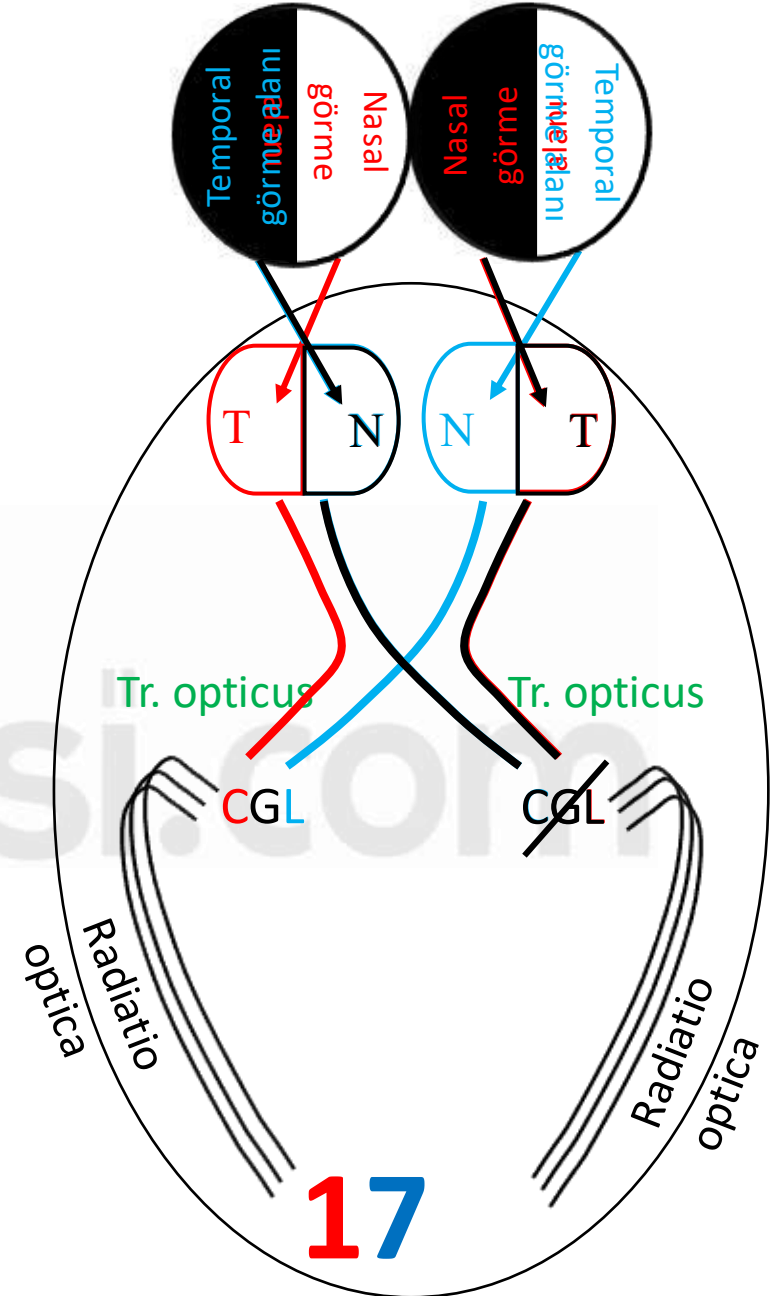

Kontralateral homonymous hemianopia
Dr. 17



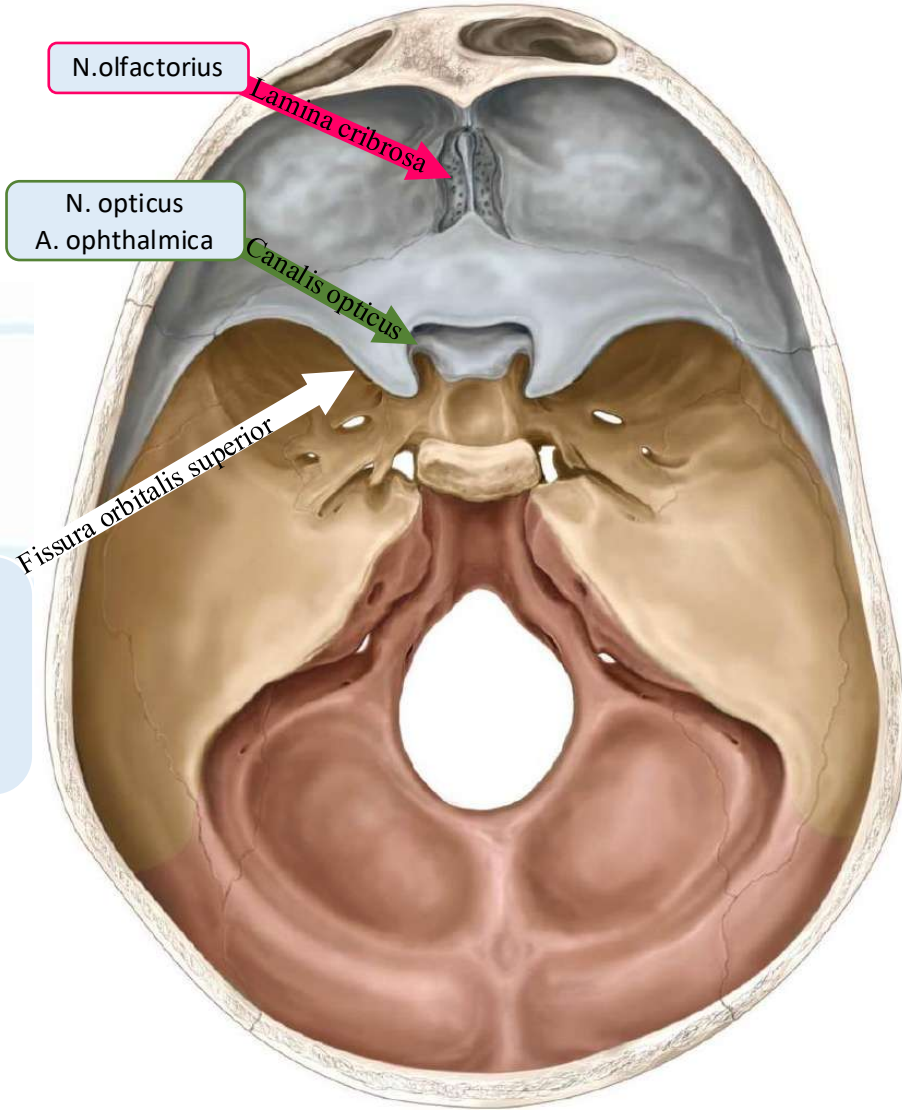

- ① M. rectus superior
- ② M. levator palpebrae superior
- ③ M. rectus medialis
- ④ M. rectus inferior
- ⑤ M. obliquus inferior

- ⑥ M. obliquus superior
- ⑦ M. rectus lateralis





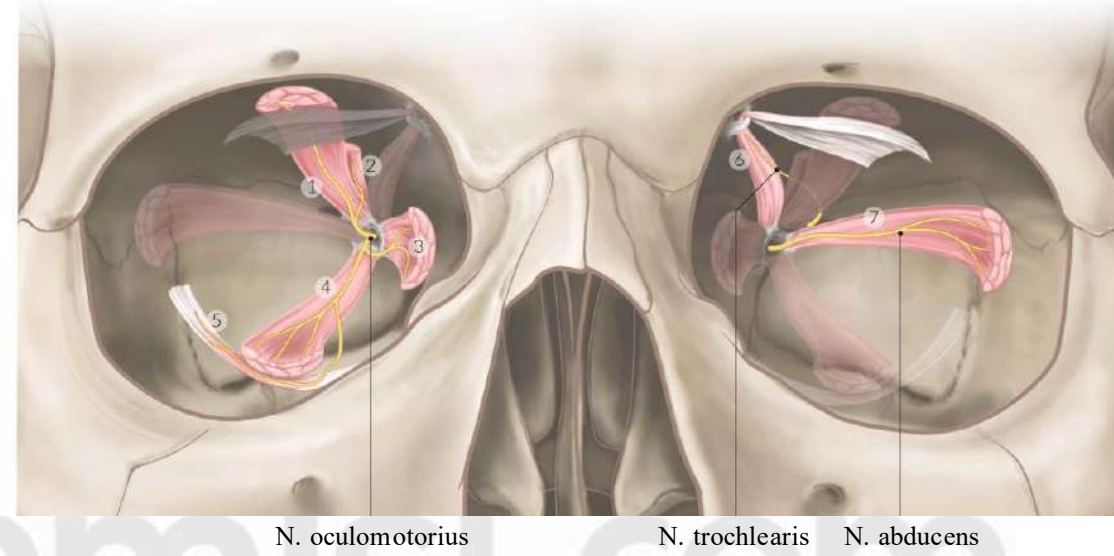

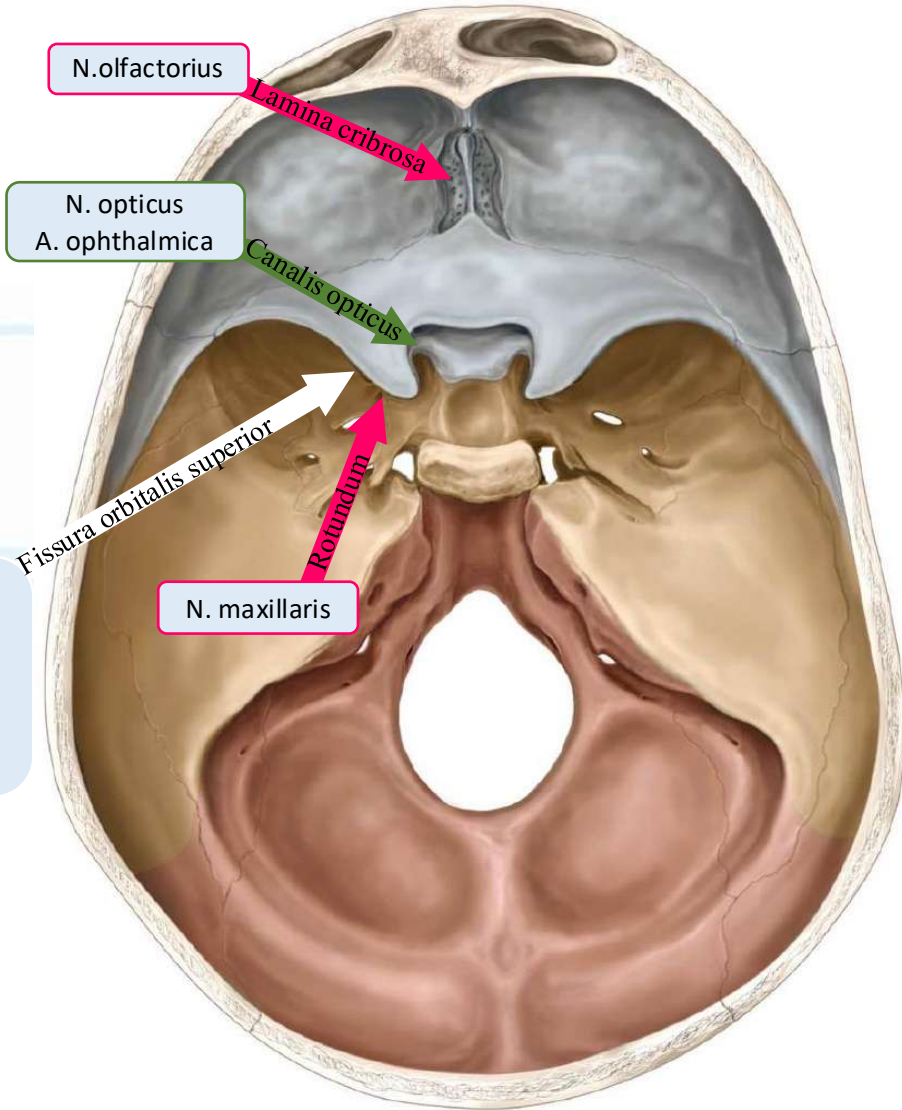

demisi.com

Orbita



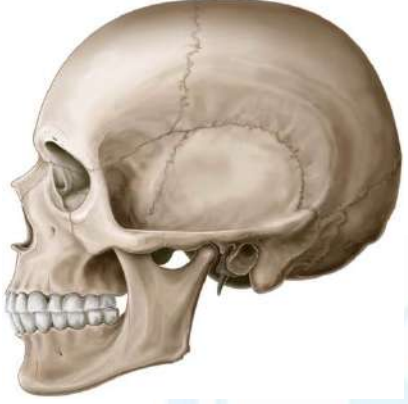

Fissura orbitalis inferior
A.v. Infraorbitalis / N. maxillaris
N. zygomaticus

Cavitas nasi

For. sphenopalatinum
A. sphenopalatina

Cavitas oris

Canalis incisivus

Canalis palatinus major
A. palatina descendens / N. palatinus major

Pharynx

Canalis palatovaginalis

Fossa pterygopalatina

N. maxillaris
N. canalis pterygoidei (Vidian)
A. maxillaris
Gang. pterygopalatinum

Canalis opticus

N. opticus / A. ophthalmica

Fissura orbitalis superior

3 / 4 / 5-1 / 6 / V. ophthalmica

Fossa crani media

For. rotundum
N. maxillaris

Canalis pterygoideus
N. canalis pterygoidei (Vidian)

For. ovale
N. mandibularis

For. spinosum
A. meningea media

Fissura pterygomaxillaris
A. maxillaris

Fossa infratemporalis



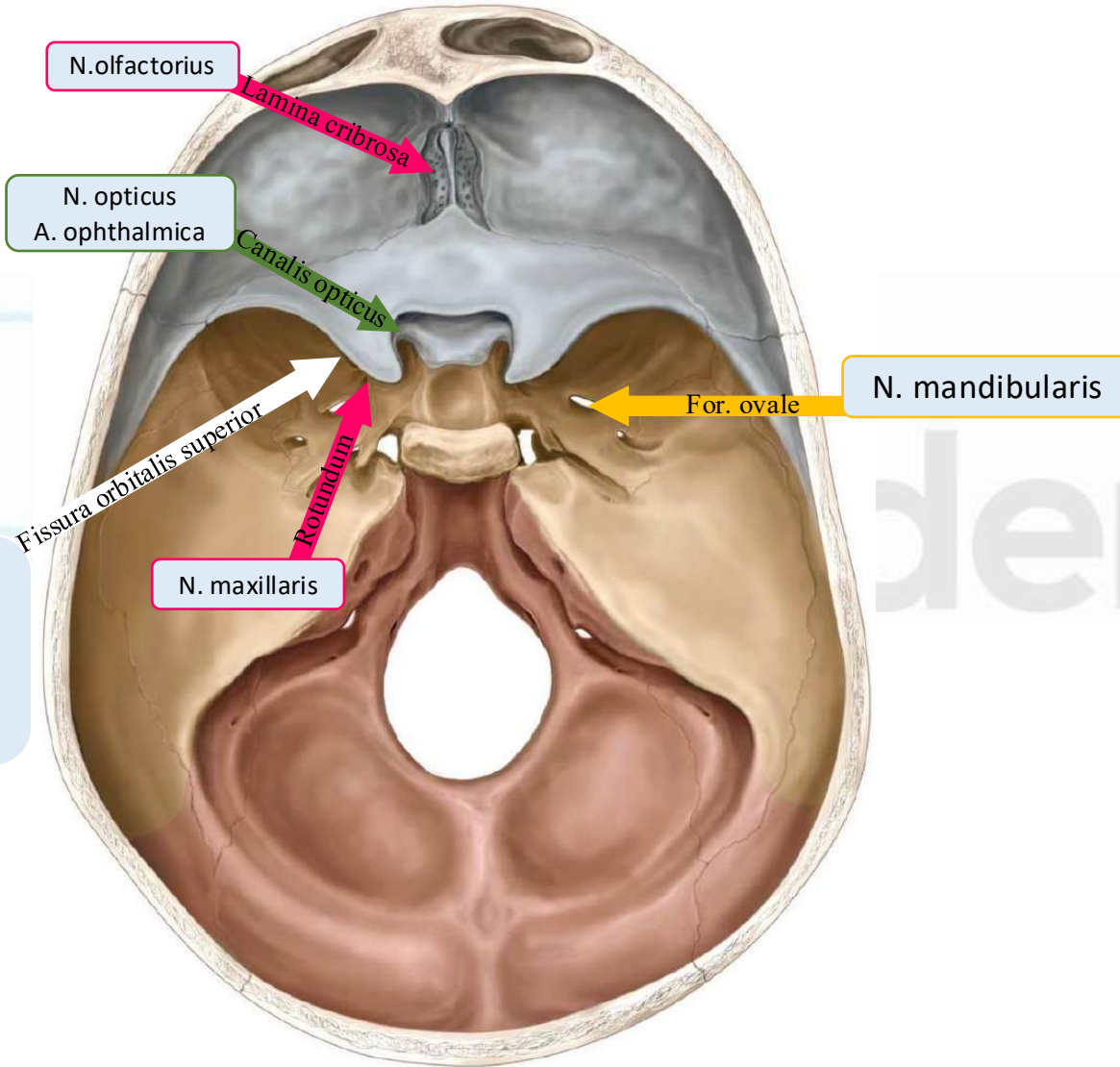

M. temporalis

M. masseter

M. pterygoideus medialis

M. pterygoideus lateralis

M. Tensor veli palatini

M. Tensor tympani

M. digastricus venter anterior

M. mylohyoideus

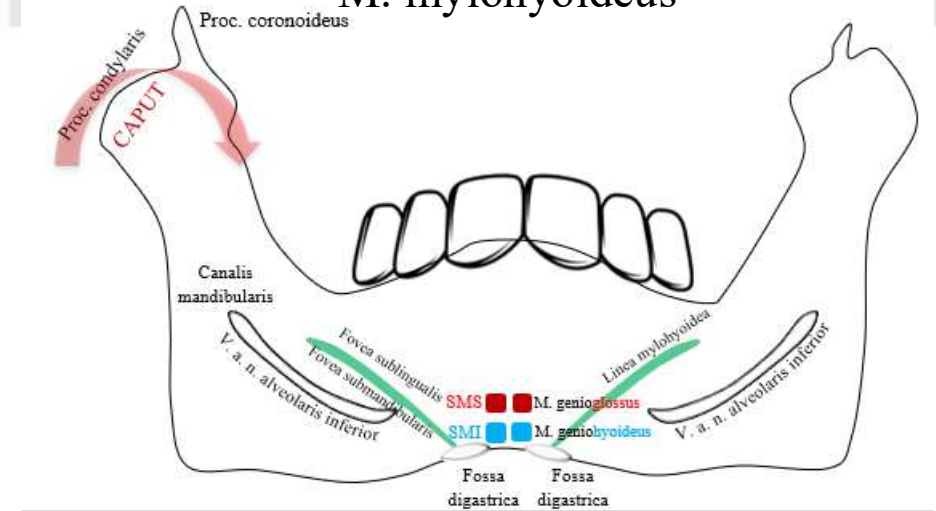

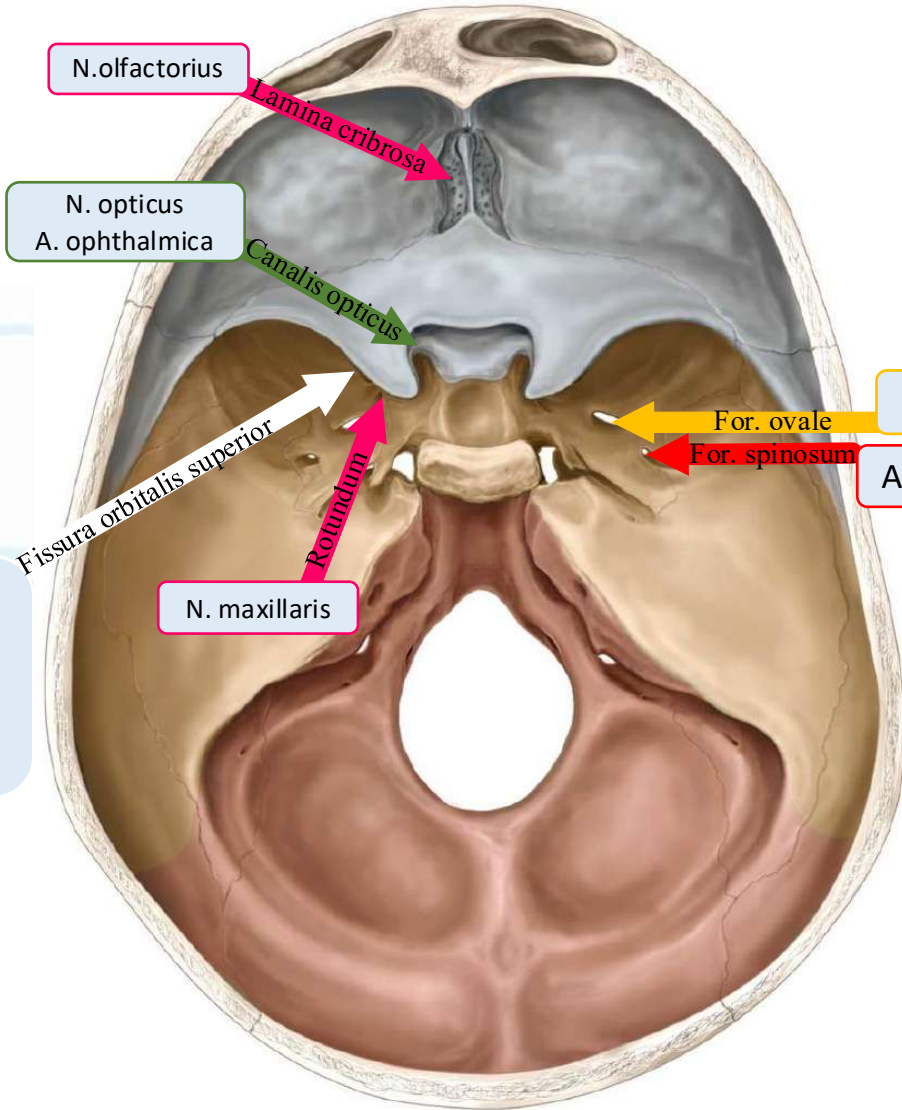

N. oculomotorius
N. trochlearis
N. ophthalmicus
N. abducens
V. ophthalmica

N. mandibularis
A. meningea media



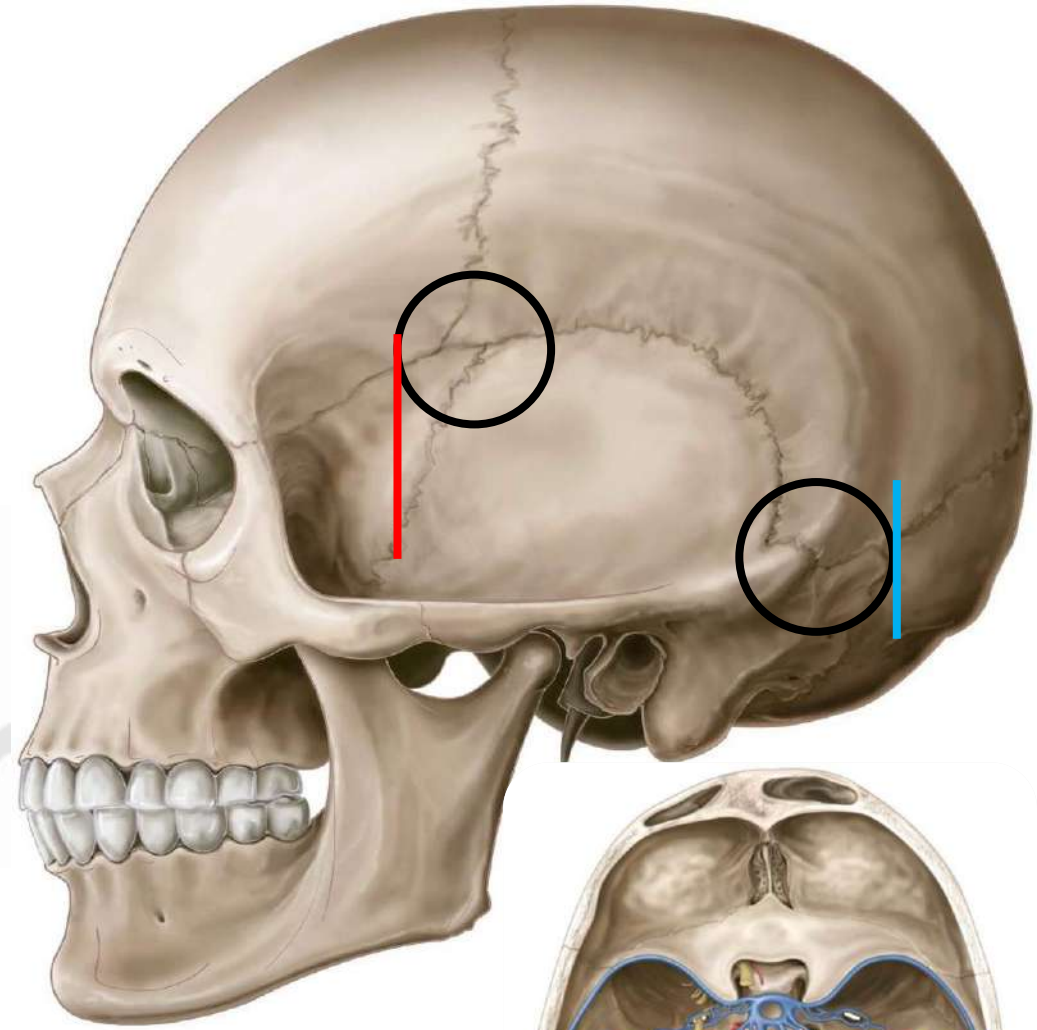

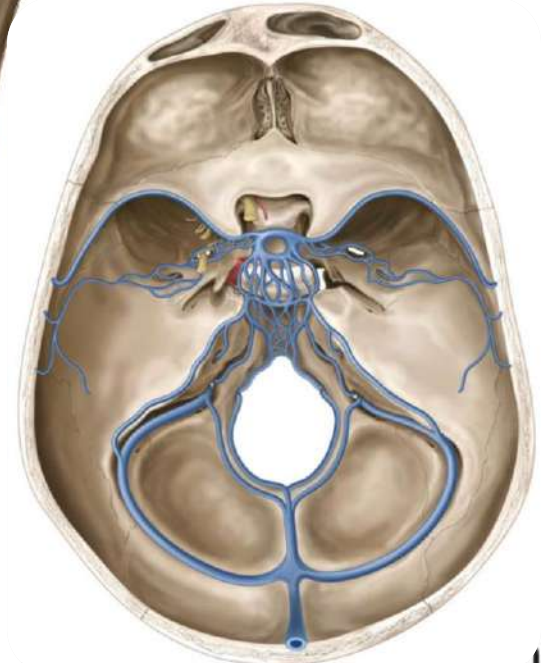

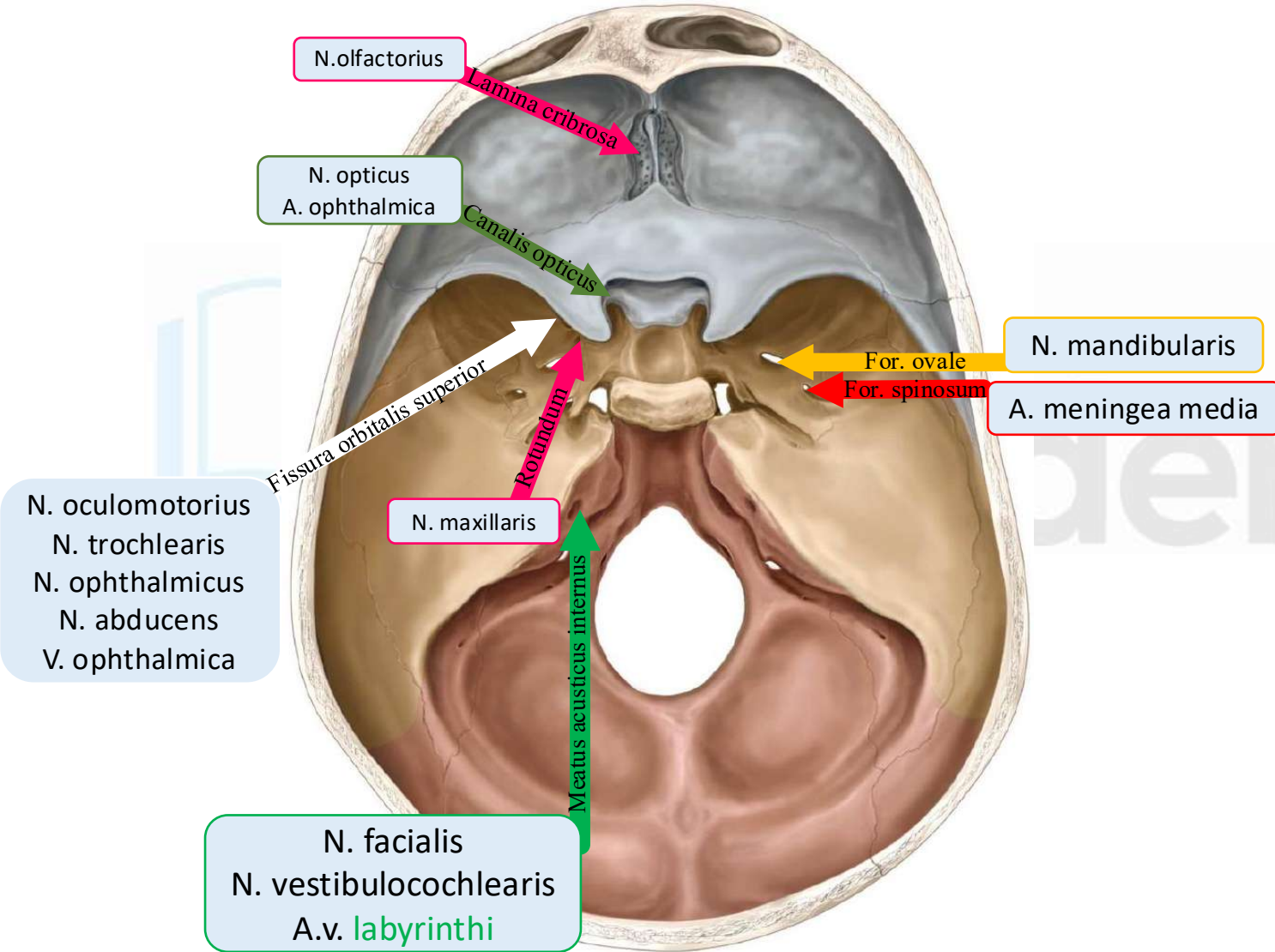

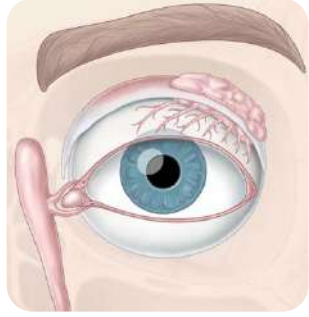

Gang.
pterygopalatinum



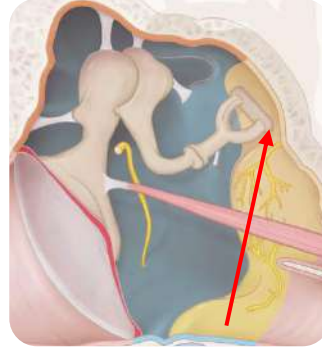

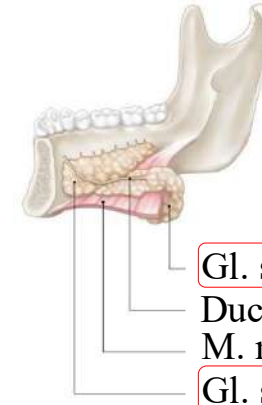

Gl. submandibularis
Ductus submandibularis
M. mylohyoideus
Gl. sublingualis



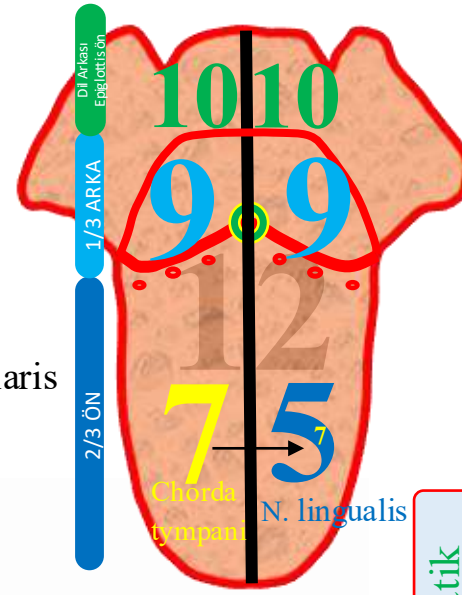

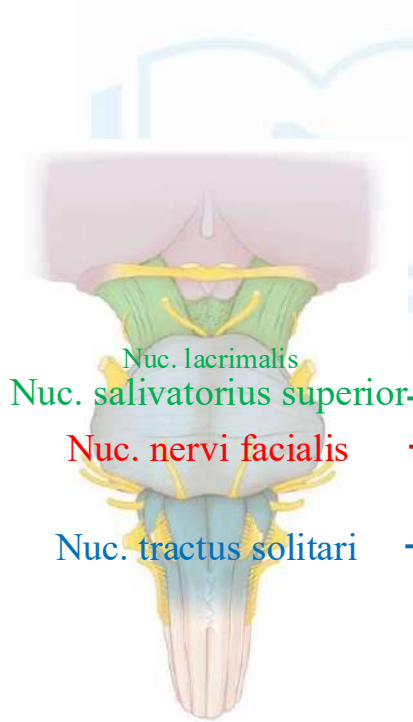

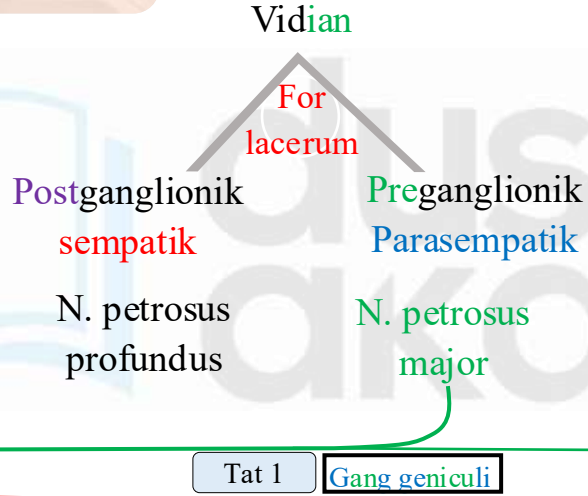

M. stapedius

N. stapedius

Gang. submandibulare

Preganglionik
Parasempatik

Chorda tympani

Fissura petrotympanica

For.
stylomastoideum

N. auricularis posterior

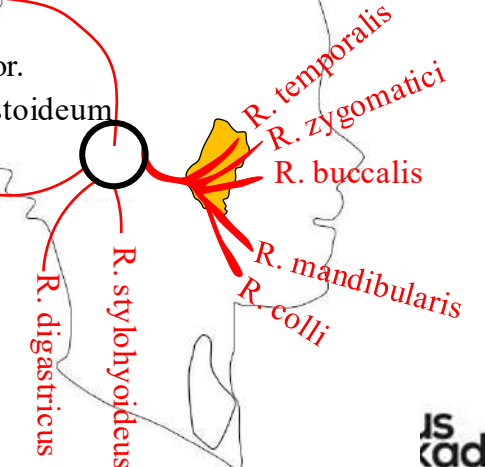

N. facialis; Motor, Duyu, Parasempatik

Nuc? Gang?

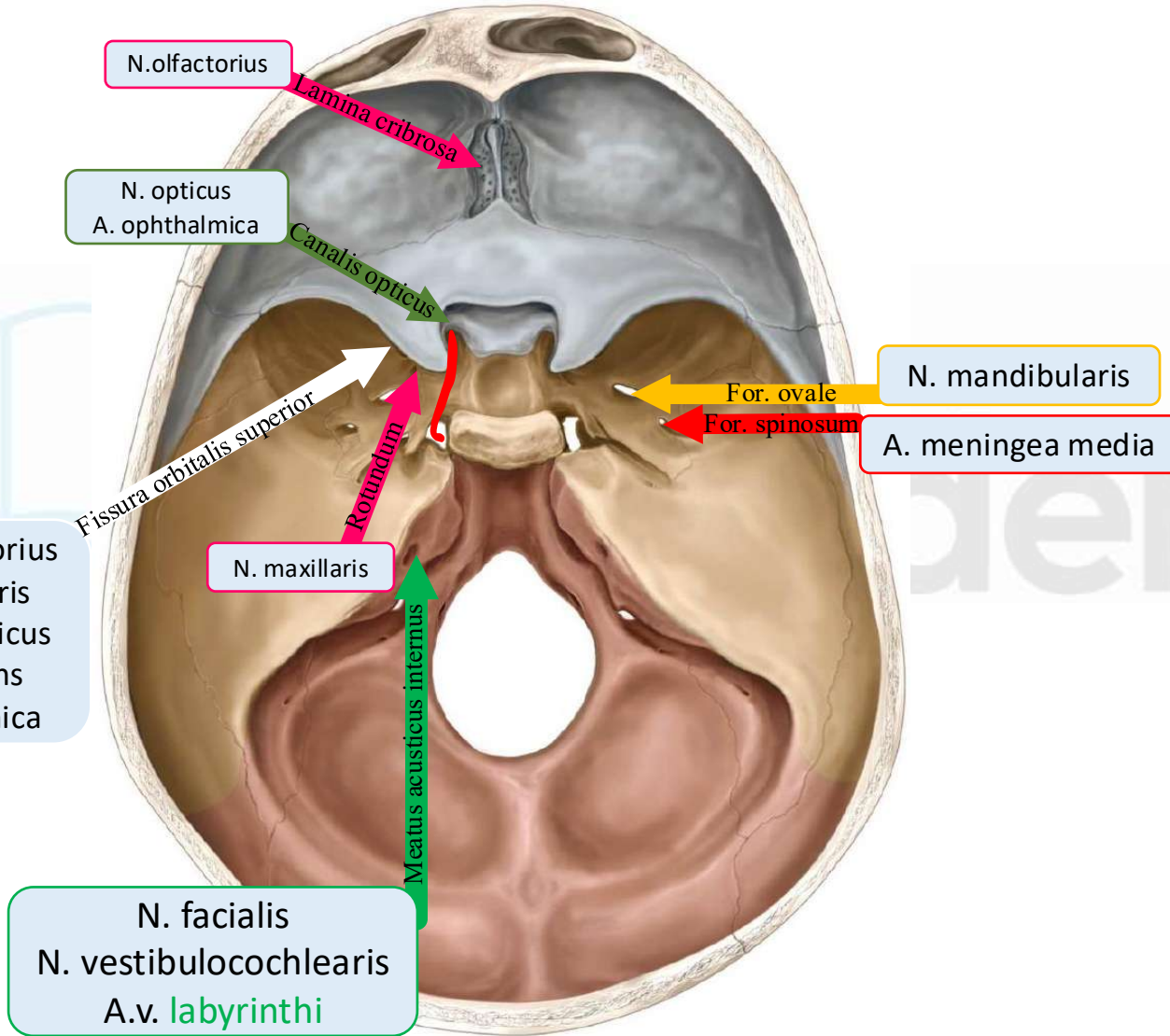

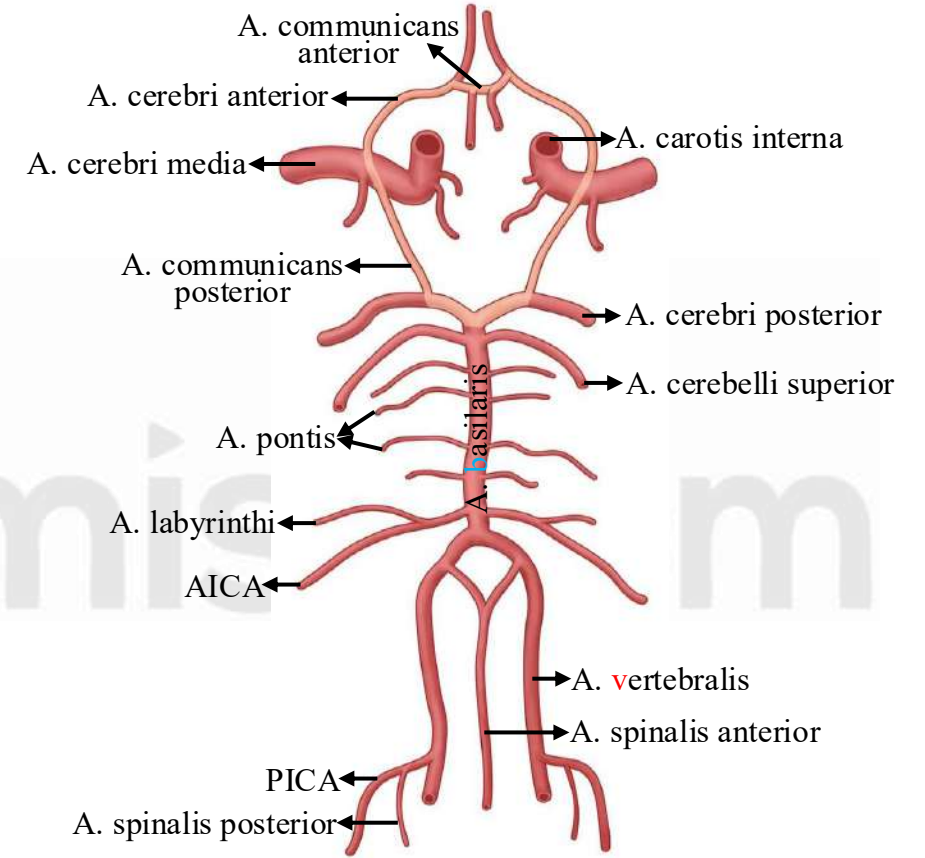

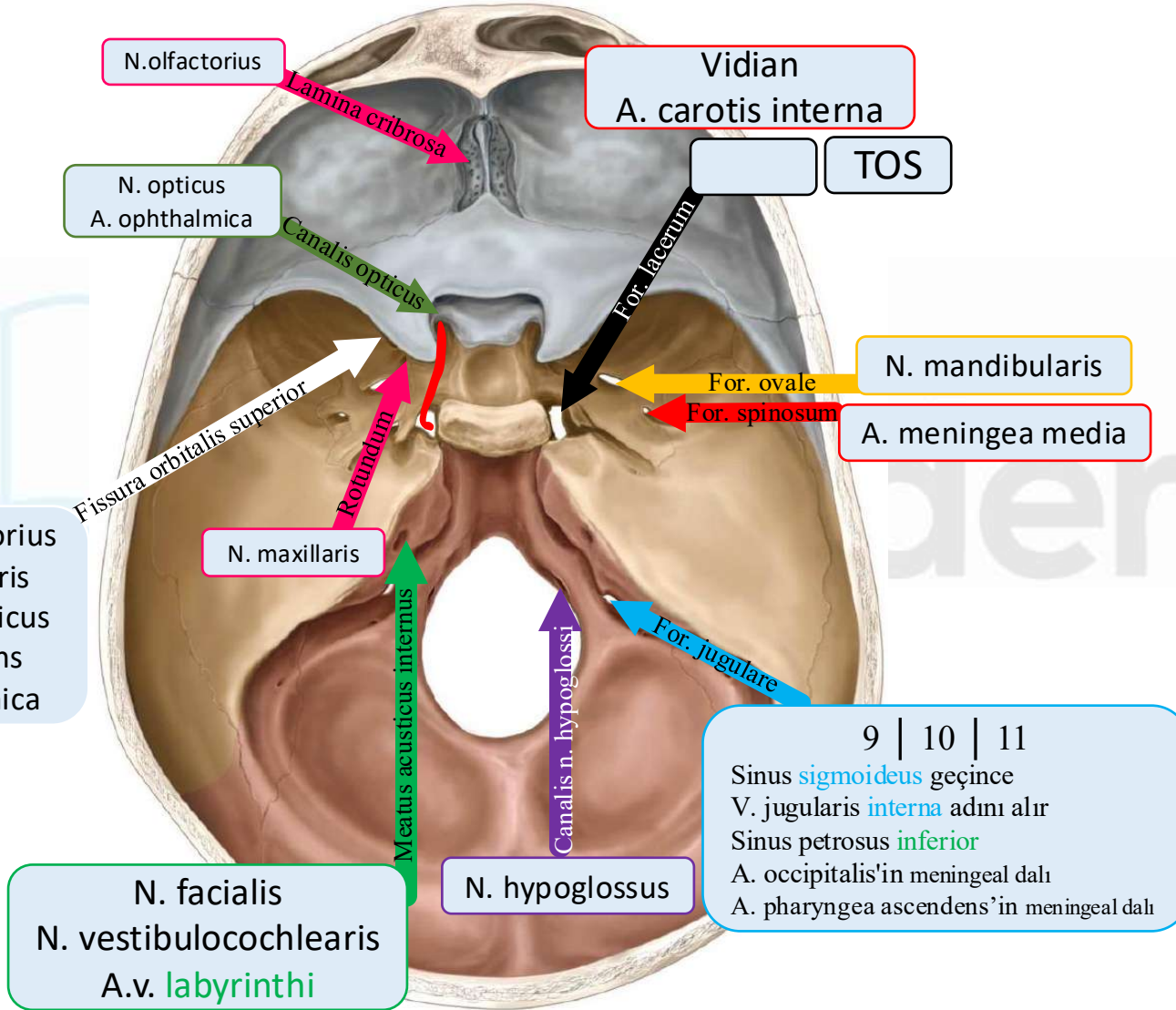

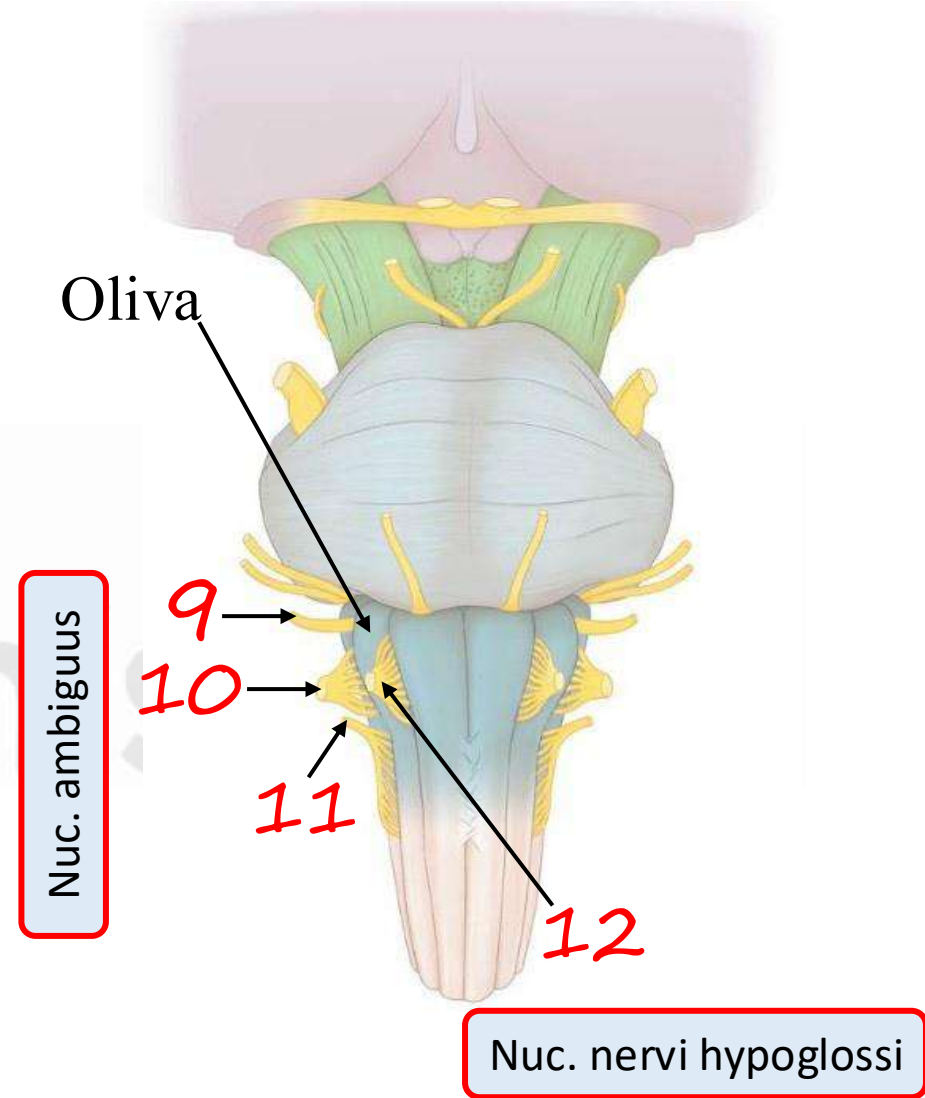

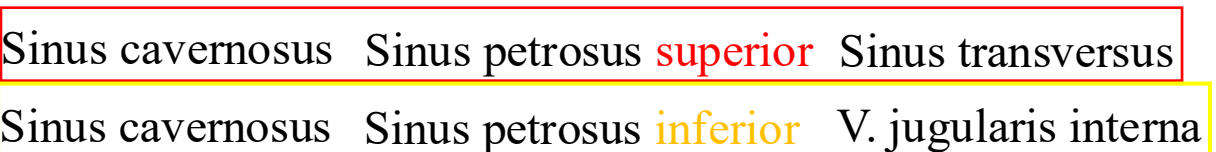

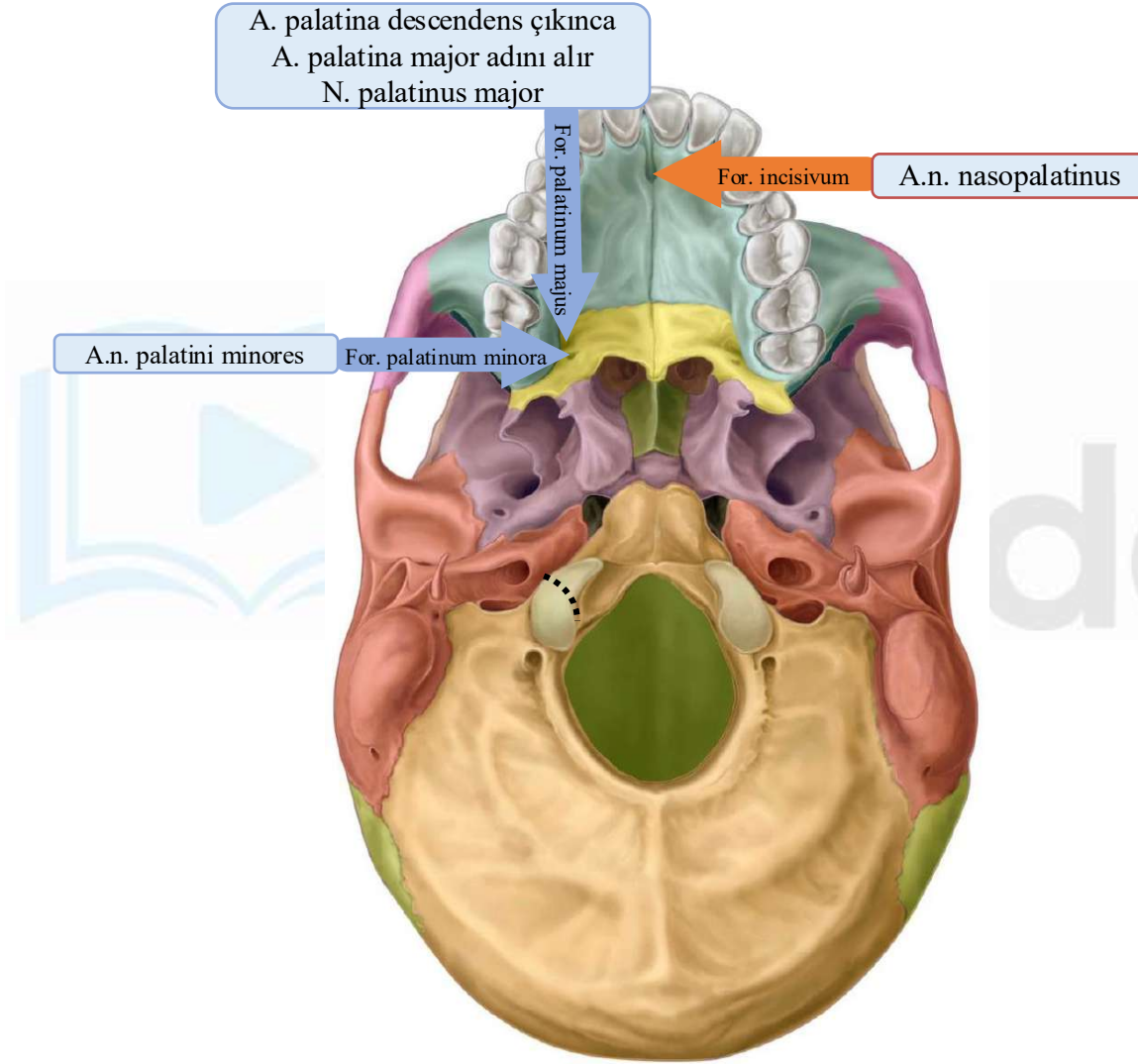

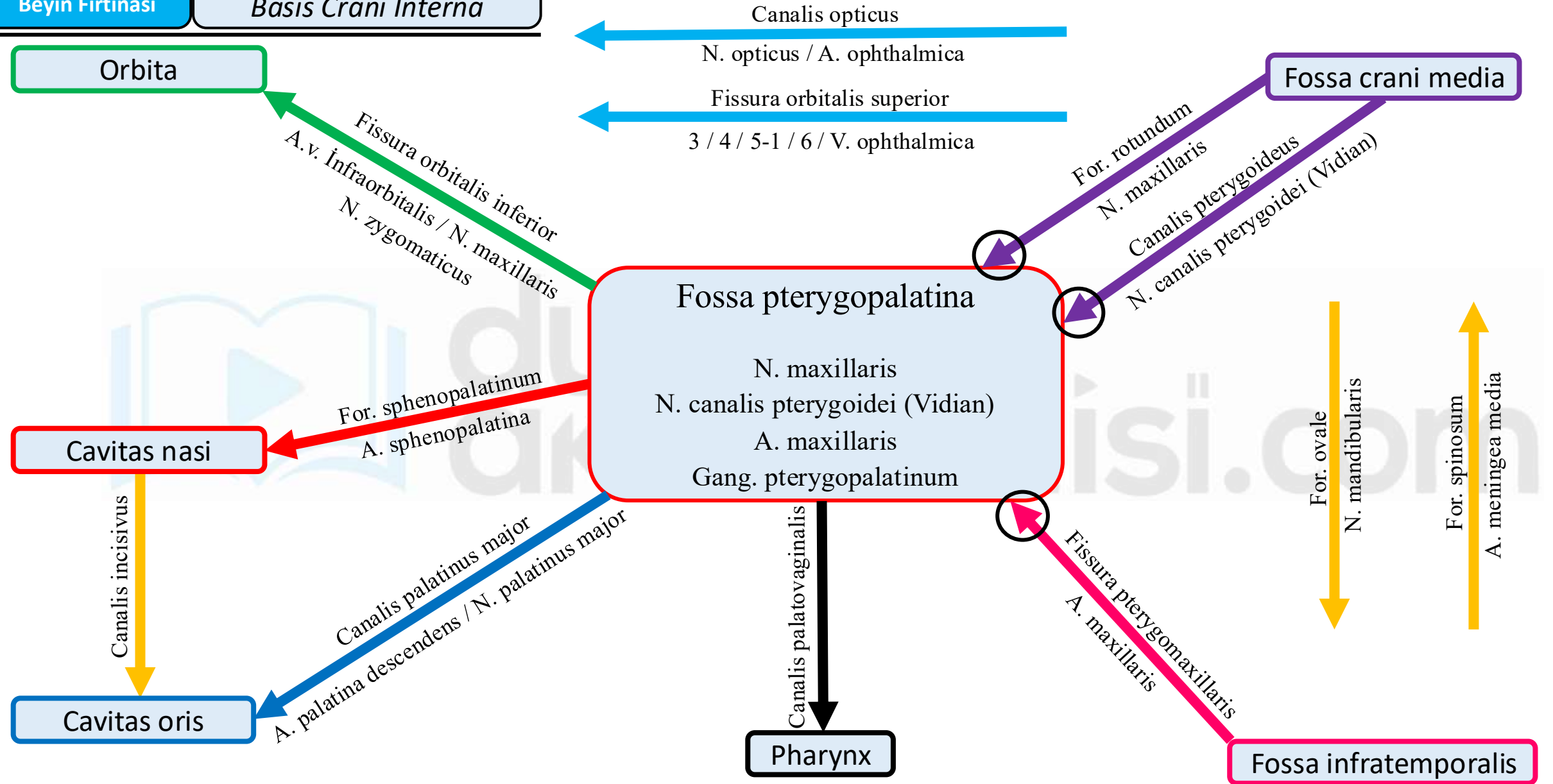

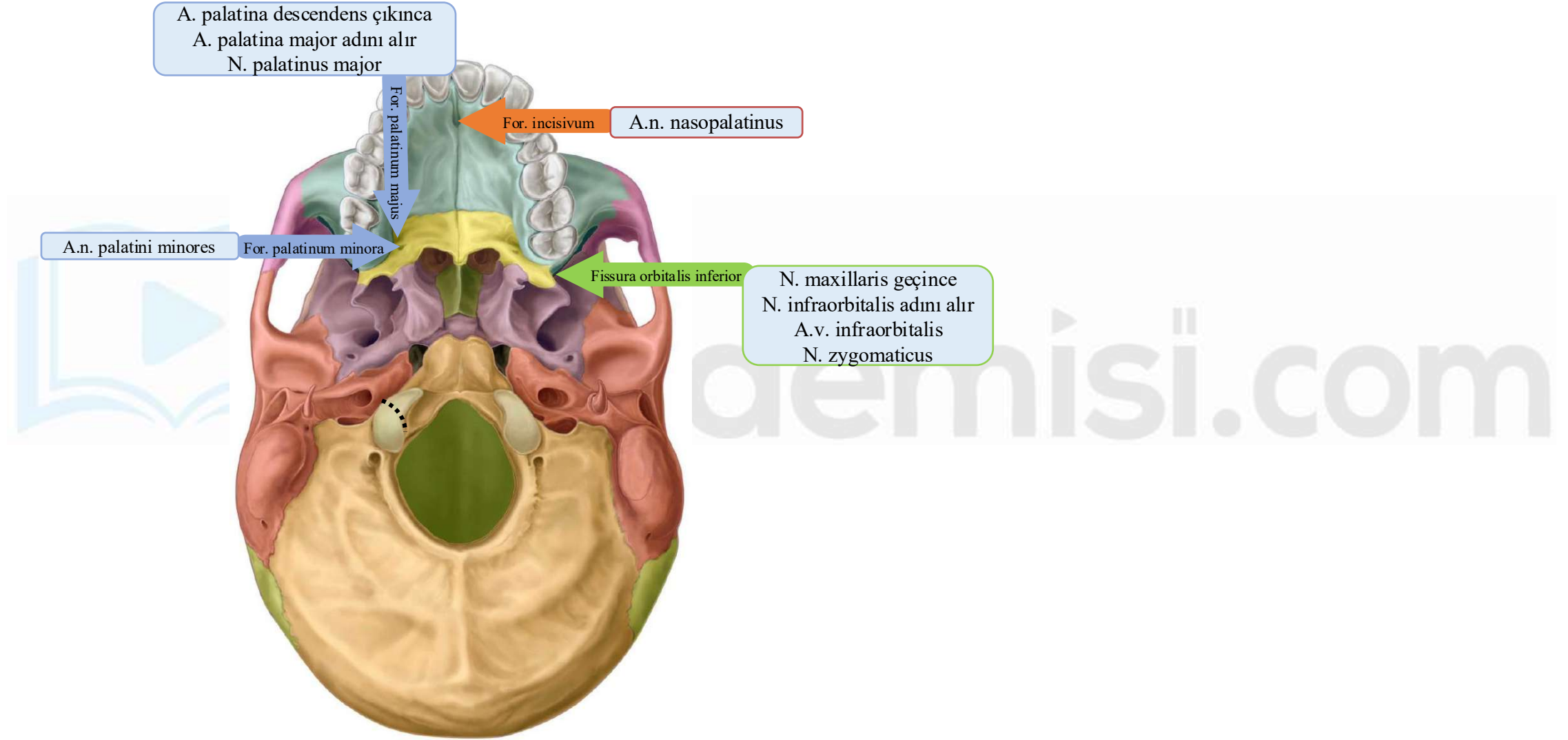

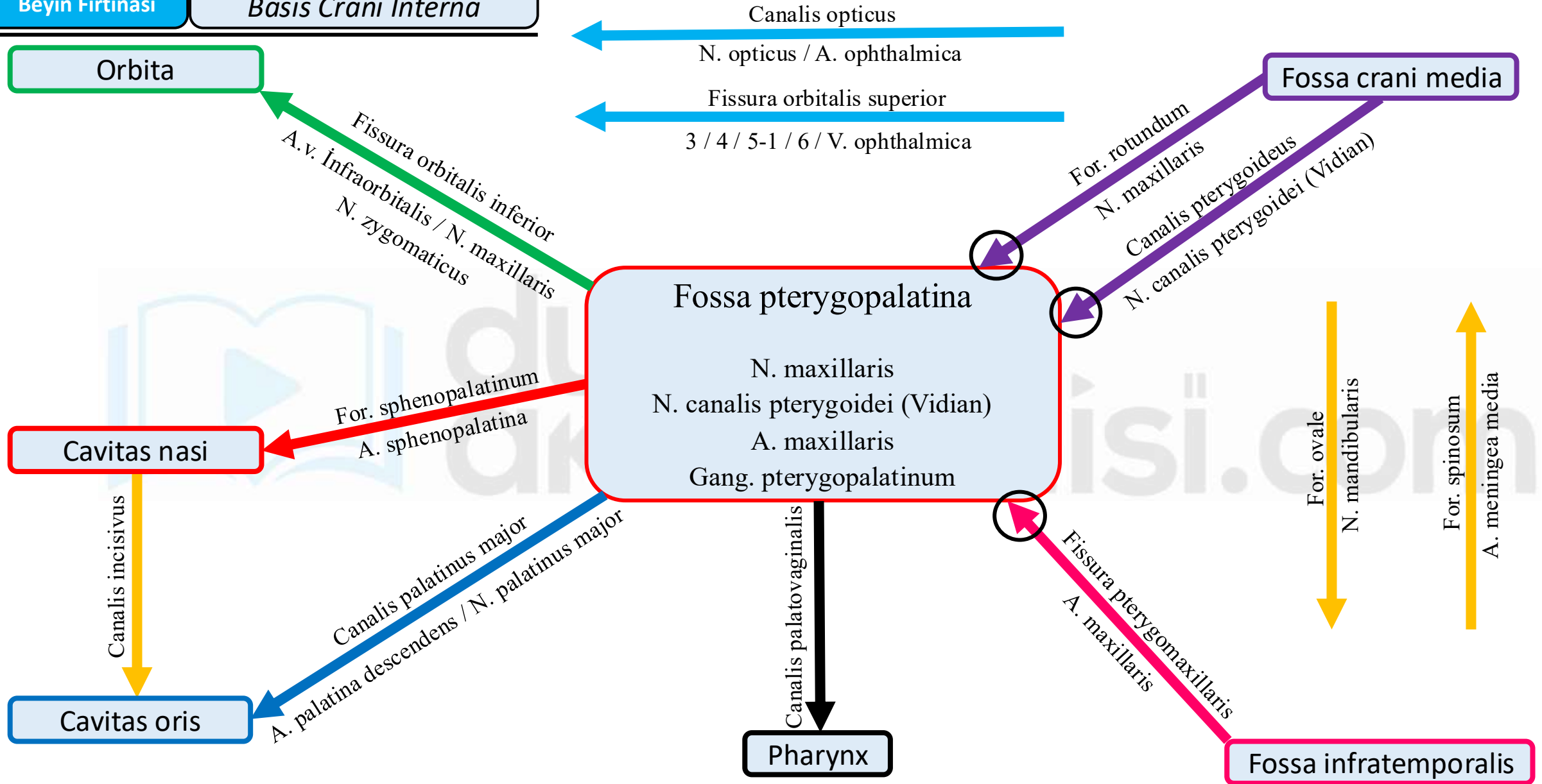

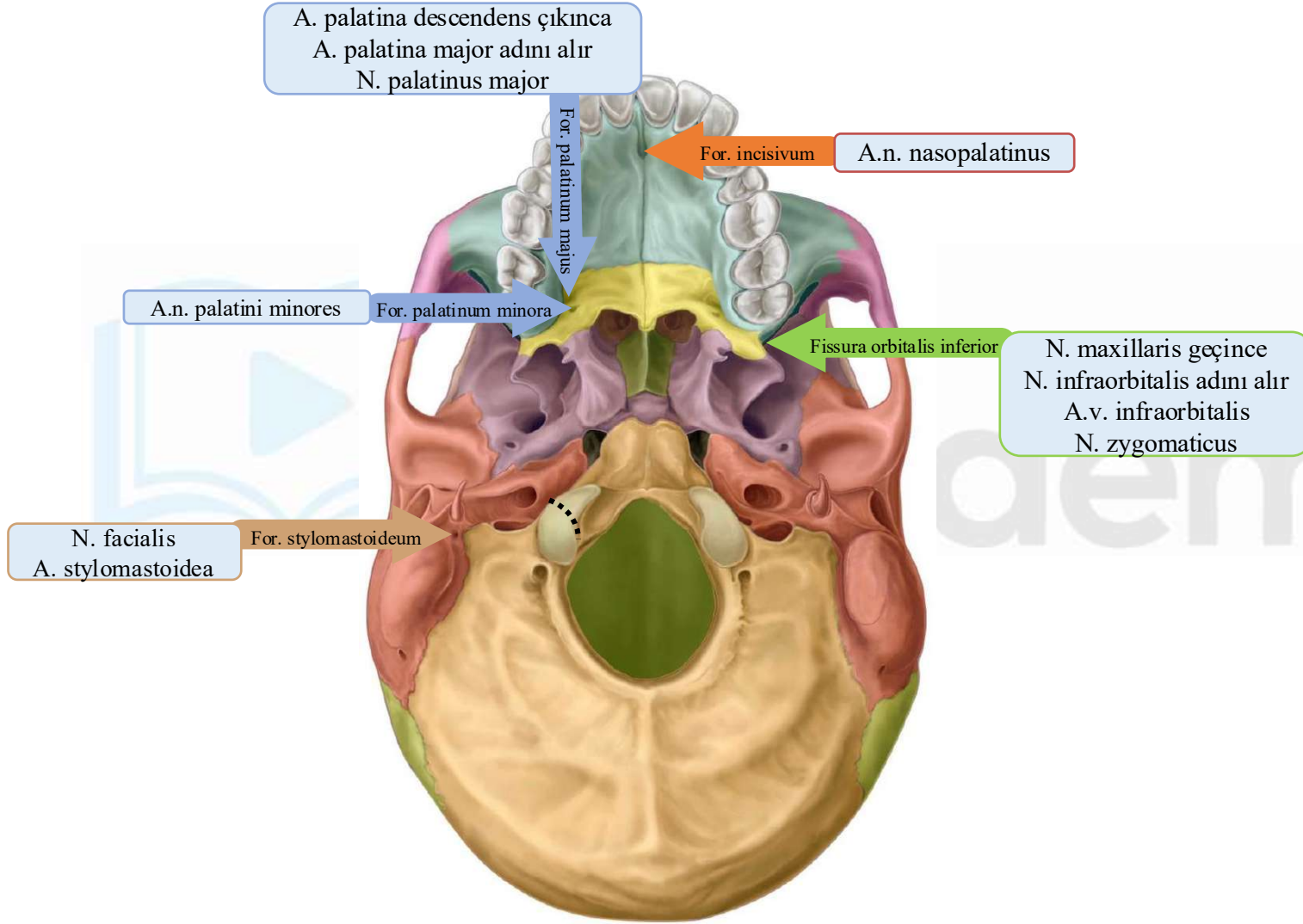

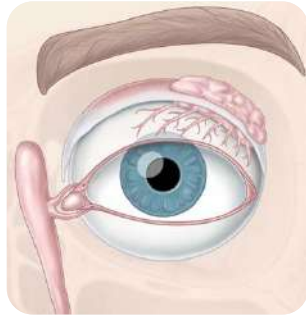

Gang.
pterygopalatinum

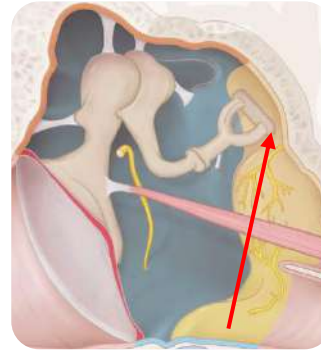

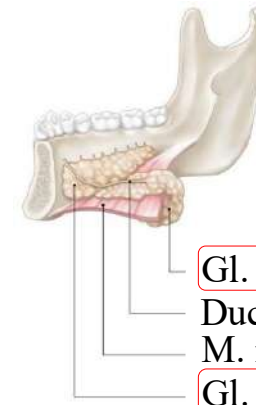

Gl. submandibularis
Ductus submandibularis
M. mylohyoideus
Gl. sublingualis

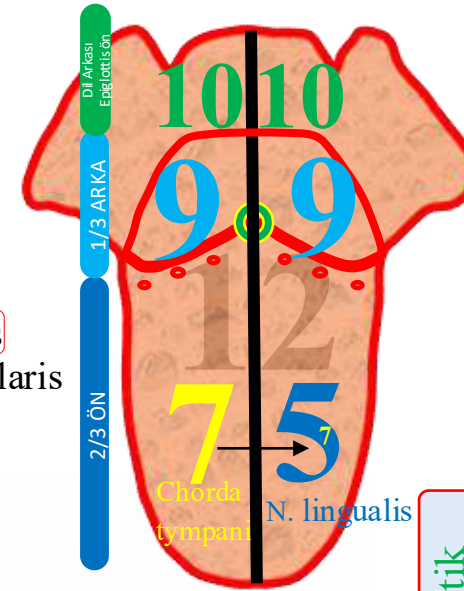

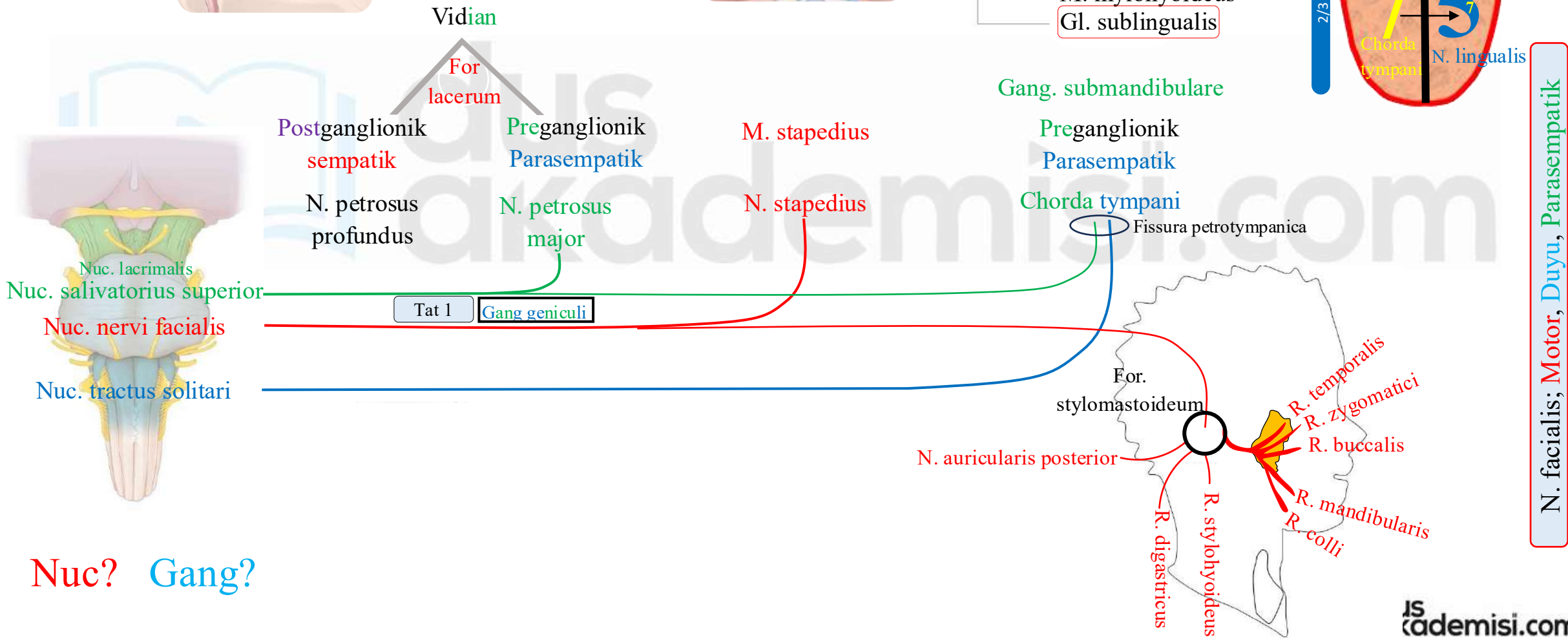

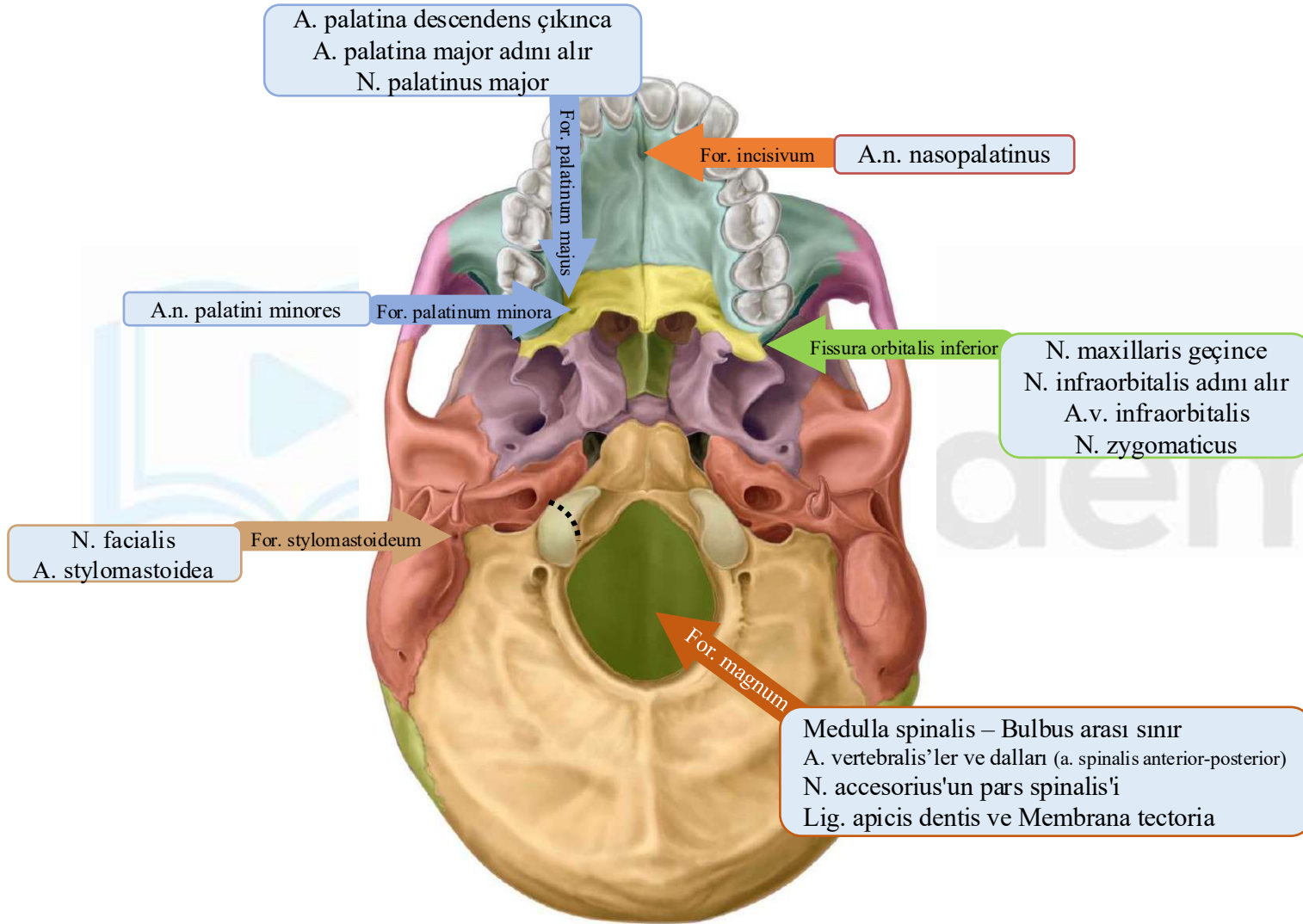

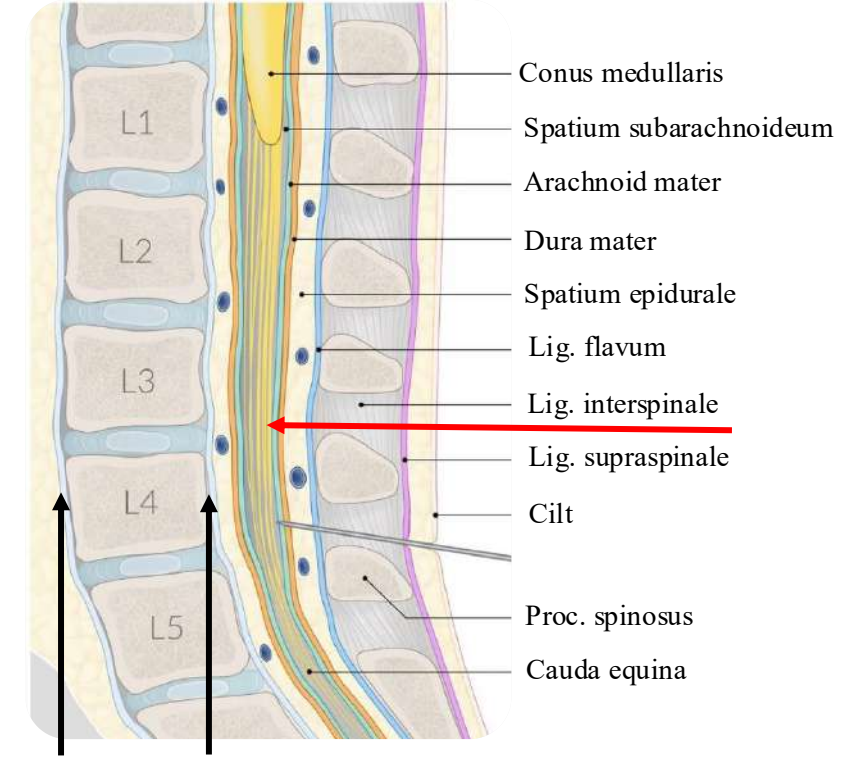

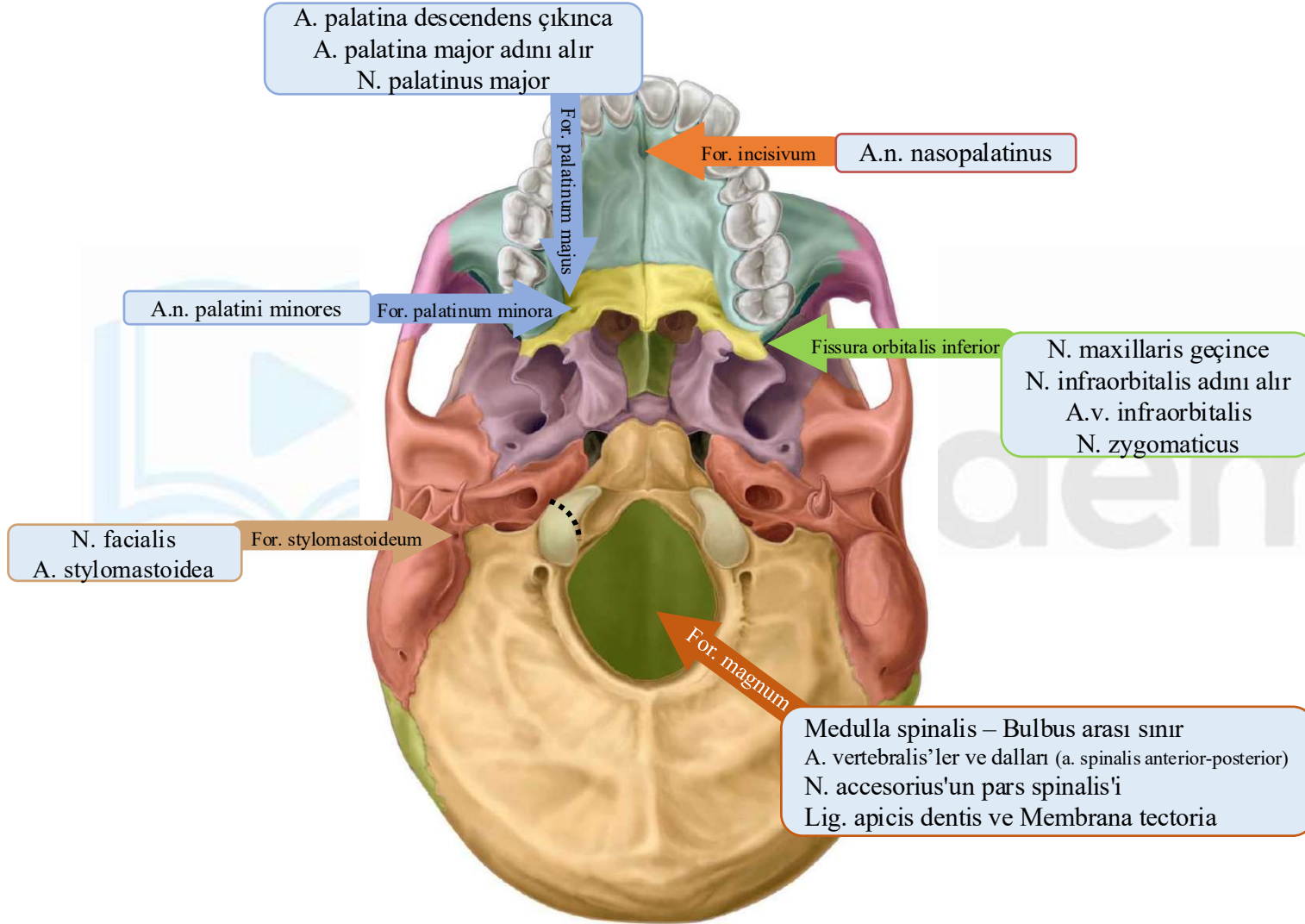

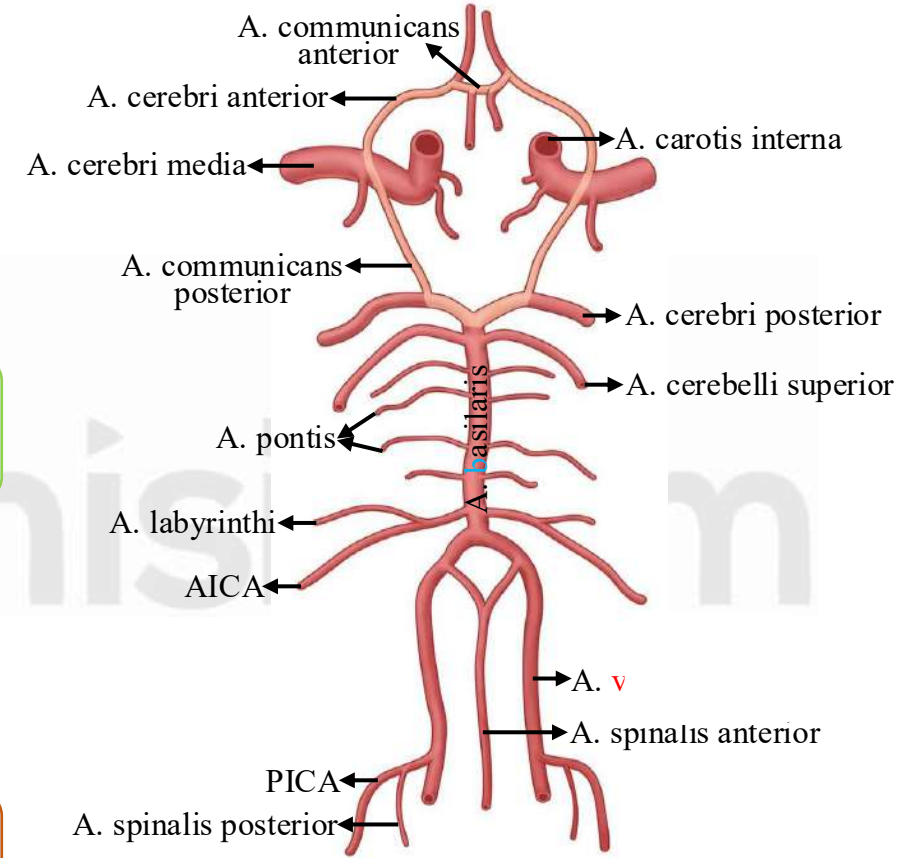

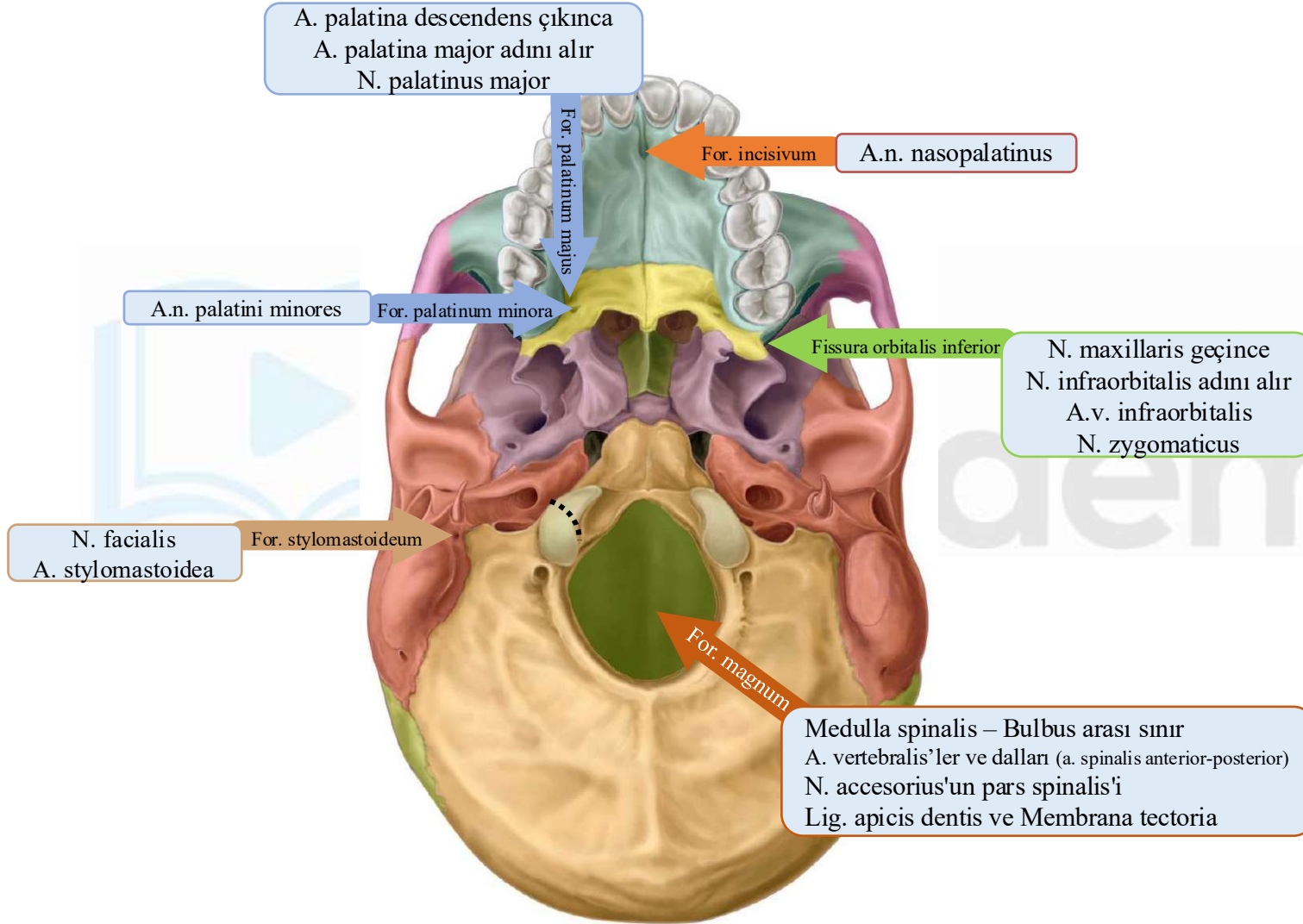

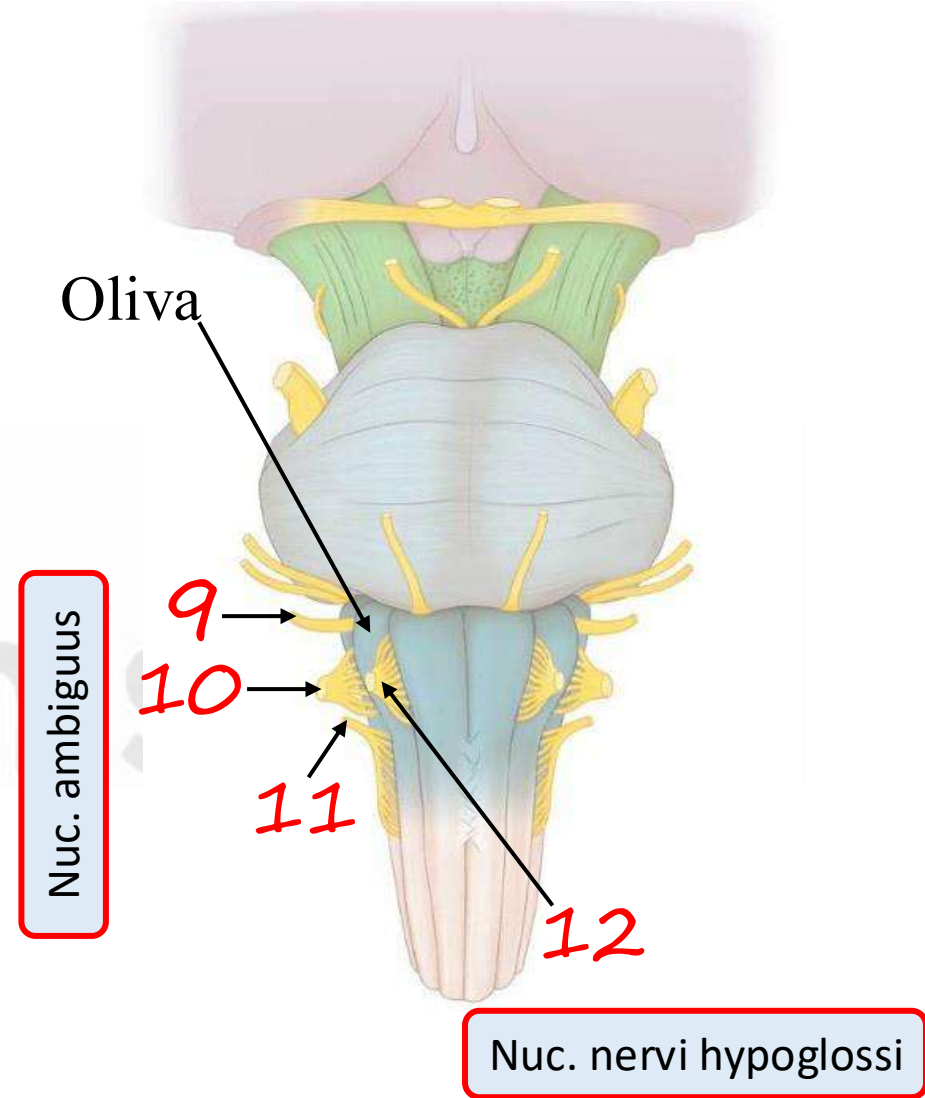

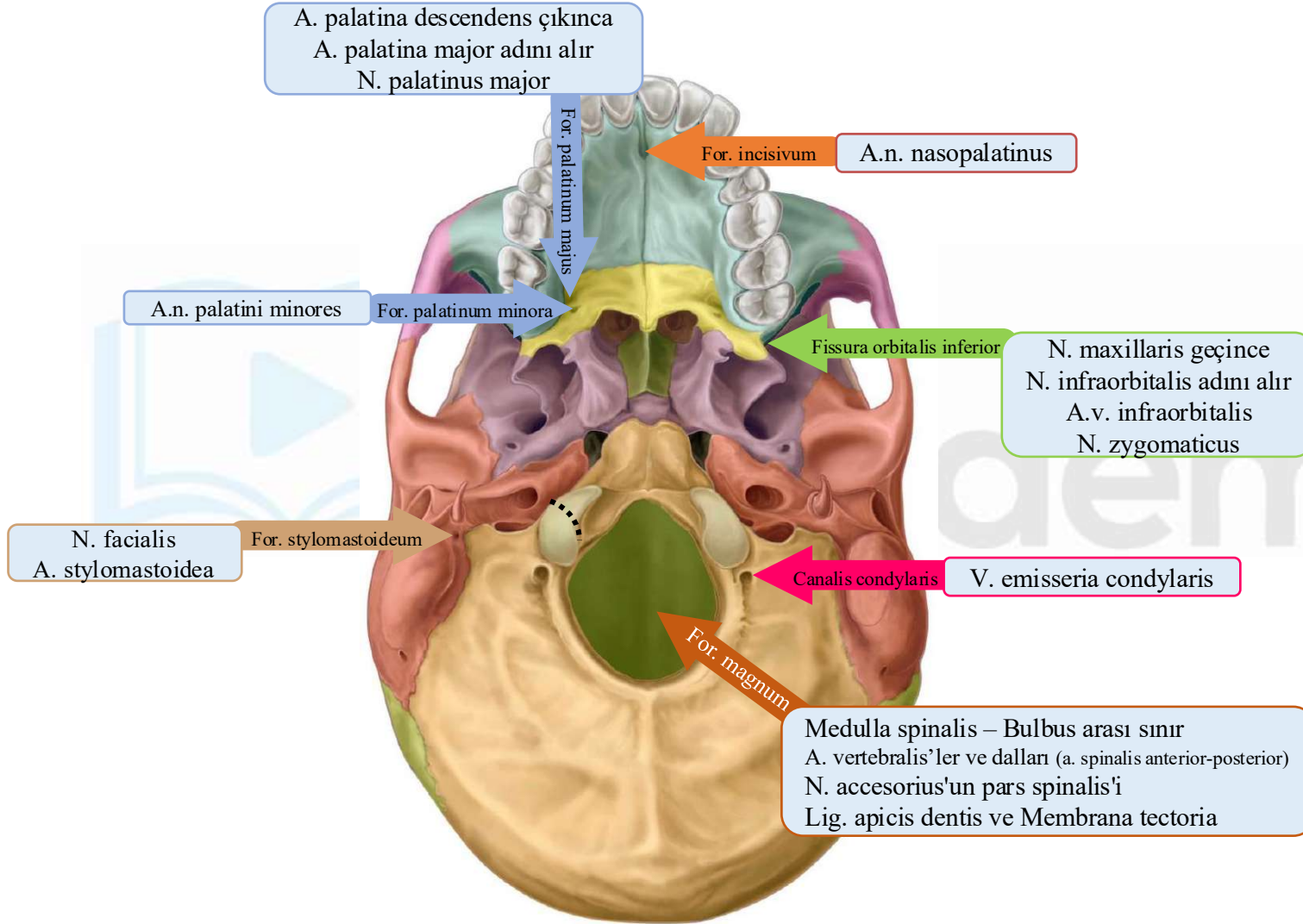

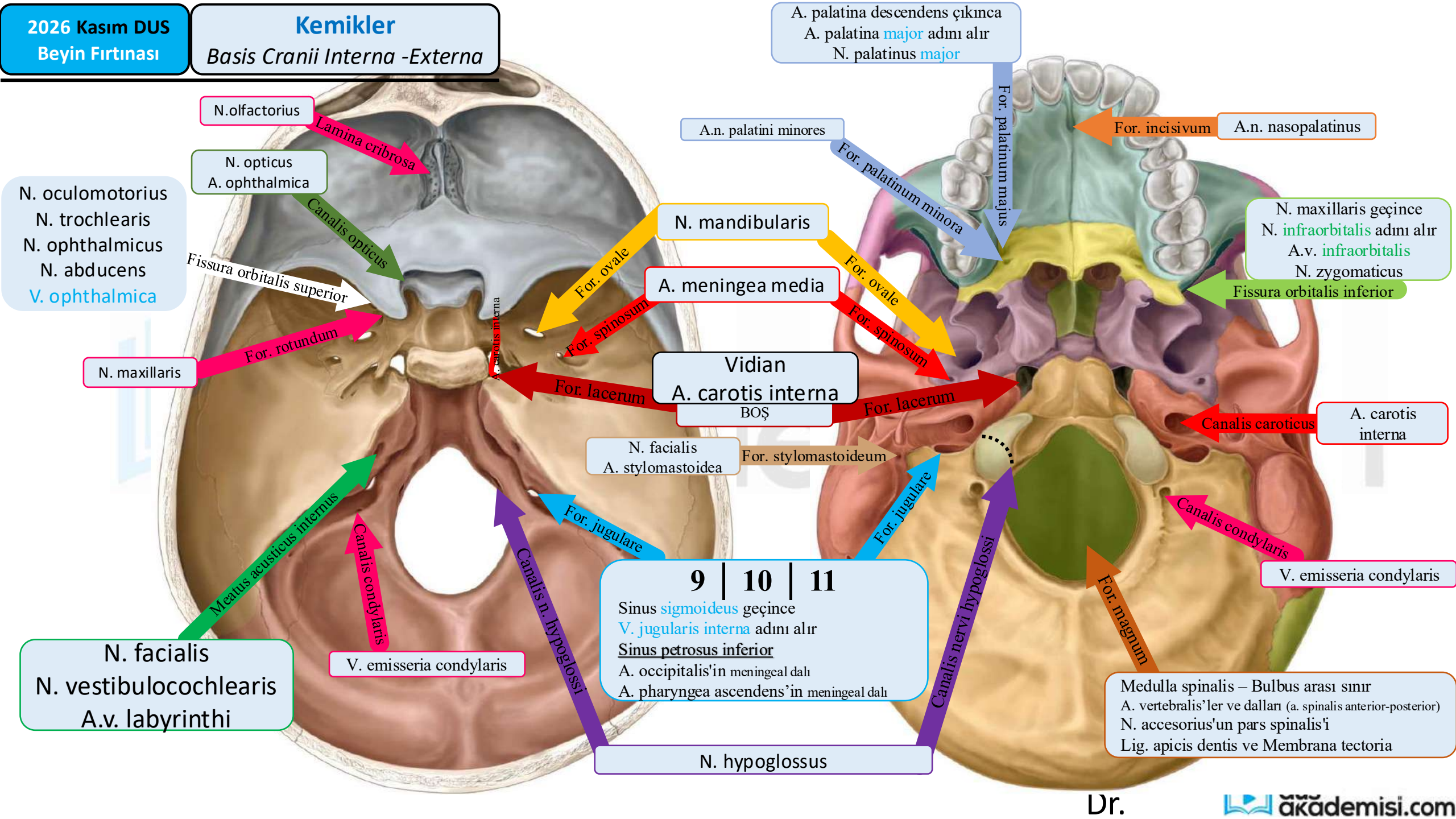

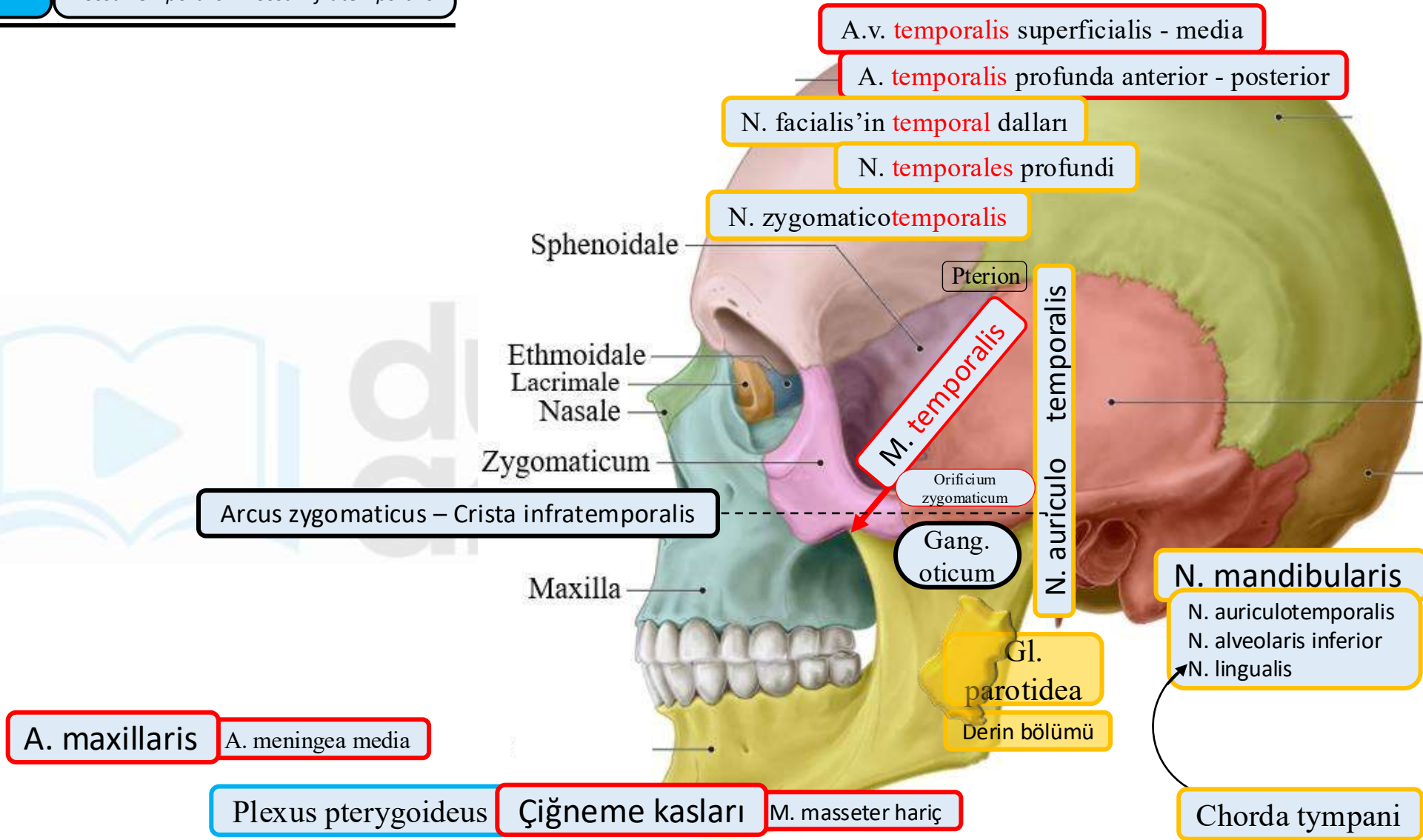

KASIM 2026

BEYİN FIRTINASI

ANATOMİ | Q

Uzm. Dr. Tamer

0537 401 61 92



drtameranatomy

dusakademisianatomy



dusakademisi.com